

EXTENDED REPORT

Globe conserving treatment of the only eye in bilateral retinoblastoma

V Lee, J L Hungerford, C Bunce, F Ahmed, J E Kingston, P N Plowman

Br J Ophthalmol 2003;**87**:1374–1380

Aims: To quantify the rates of eye preservation and patient survival, local tumour relapse and recurrence, and development of new tumours in the remaining eye of children with bilateral retinoblastoma with one eye already enucleated. Also, in the same children, to describe the types of primary and secondary treatment procedures, and to define the anatomical outcome.

Methods: This is a retrospective observational case series report. The study participants consisted of 107 patients with bilateral retinoblastoma with one eye enucleated within 1 month of baseline examination and had their remaining eye treated conservatively. The main outcome measure were: primary treatment failures, new tumours, enucleation of the only eye, death, remission, and anatomical outcomes (retinal detachment, vitreous haemorrhage, and cataract).

Results: The median age at diagnosis was 8.4 (range 0.2–44, SD 10.1) months with a median ophthalmic follow up of 44.3 (8.1–114, SD 10.1) months. In 22 of the 107 patients (21%) the treated eye was in Reese Ellsworth groups I or II and in the remaining 85 (79%) in groups III–V at diagnosis. The primary treatment was cryotherapy in 14% (15/107) of eyes, radioactive plaque brachytherapy in 3.7% (4/107), and chemotherapy in 10% (11/107). It was lens sparing radiotherapy in 37% (40/107), whole eye radiotherapy in 29% (31/107), combined radiotherapy and chemotherapy in 2.8% (3/107), chemothermotherapy in 0.9% (1/107), and combined focal therapy in 1.8% (2/107). The primary treatment failed to achieve local tumour control during the follow up period in 37% (40/107) of eyes. In 17 eyes failure was due to inadequate control of the presenting tumour, in 16 to development of a new tumour, and in eight eyes to a combination of both. 35 (88%) of the 40 failures were managed by secondary conservative treatment and the remaining five were treated by enucleation of the only eye. There were eight (7.4%) deaths and the 3 year survival rate was 93% (100/108). Anatomical results included vitreous haemorrhage in four cases, tractional retinal detachment also in four cases, and 24 children required cataract surgery.

Conclusions: Aggressive conservative treatment achieved a good rate of globe salvage without impairing survival.

See end of article for authors' affiliations

Correspondence to:
Mr John Hungerford,
Ocular Oncology Service,
St Bartholomew's and
Moorfields Eye Hospitals,
City Road, London EC1V
2PD, UK;
John.Hungerford@bartsandthelondon.nhs.uk

Accepted for publication
16 February 2002

The primary aim of treatment in retinoblastoma is the prevention of death from metastases. The tumour is eminently curable, with an overall 3 year survival rate of between 88%¹ and 93%.² Consequently, in developed countries, the emphasis of treatment strategies is on conservative techniques designed to achieve the secondary objective of preserving vision. In the 1970s, we reported that one in five³ patients presenting with bilateral retinoblastoma suffer the eventual loss of both eyes. When a child has already lost one eye from retinoblastoma, preservation of a functional remaining eye becomes a major issue for the patient, the family, and the clinician. Difficult management decisions have to be made that strike a safe balance between, on the one hand, the potential benefits of preserving the eye with useful visual function and, on the other, the hazards of local treatment failure leading to metastatic disease. There is also a risk that excessive treatment might induce second, non-ocular cancers to which children with bilateral and therefore genetically determined retinoblastoma are particularly susceptible.⁴

PATIENTS AND METHODS

Inclusion and exclusion criteria

The study was a retrospective observational case series report of children treated between January 1983 and July 1997. Included in the study were all patients presenting with bilateral retinoblastoma who had one eye enucleated and globe conserving treatment of their remaining (study) eye

commenced within 1 month of baseline examination. To ensure a consistent management approach, one ocular oncologist (JLH), one paediatric oncologist (JEK), and one radiotherapist (PNP) treated all the study patients. The following were excluded from the study: children who had globe conserving treatment for the tumours in both eyes for more than 1 month after baseline examinations and children who were referred to our service after retinoblastoma treatment was initiated elsewhere.

Examination, treatment, and follow up protocol

One of the authors (JLH) performed indirect ophthalmoscopy with scleral indentation under general anaesthesia on every patient at the baseline examination. All patients underwent B-scan ultrasonography of the eye to document the size and extent of the tumours and computed tomography of the brain and orbits to detect any intracranial extension. The paediatric oncologist (JEK) performed a systemic metastatic evaluation on each patient together with genetic testing for the 13q deletion. The decision to remove the first eye was based on one or more of the following findings: presence of tumour in the anterior segment with or without rubeotic glaucoma, extensive tumour filling more than half of the globe and/or involvement of the optic nerve. After enucleation, the patients then underwent a variety of globe conserving treatments for their remaining eye based on the extent of disease. The treatment initiated to control the tumour(s) in

the study eye found at baseline examination was designated as the primary treatment, and any further treatment for failure to respond, relapse or recurrence of the original tumour(s), and/or for new tumours was defined as secondary treatment. Triple freeze-thaw cryotherapy was the primary treatment of choice for single or multiple pre-equatorial tumours 6 mm or less in diameter. In the early part of the study period indirect xenon arc photocoagulation was used as a primary treatment for small post-equatorial tumours. Radioactive plaque brachytherapy was the preferred primary treatment for single tumours more than 6 mm and up to 13 mm in diameter. Early in the study, this was administered using a cobalt-60 plaque, later with an iodine-125, and finally with a ruthenium-106/rhodium-106 applicator. This method was also used as a secondary treatment for single tumours which had remained uncontrolled with laser or cryotherapy or for tumours that had relapsed locally. An iridium-192/platinum wire⁵ has been used as a secondary treatment since 1987 to treat more diffuse disease such as a vitreous base tumour recurrence. Diode laser chemothermotherapy⁶ (CTT) has been used since the mid-1990s to treat small tumours in Reese Ellsworth group I or II patients with tumours too posterior for plaque or cryotherapy treatment. Intravitreal thiotepa was occasionally used as a last resort treatment for vitreous seeding in an only eye with good or potentially good visual acuity where all other conventional forms of treatment had been exhausted. All the treatments described above were designated as focal treatments in this study. Before 1985 all tumours that were unsuitable for focal treatment underwent external beam whole eye radiotherapy (WERT).⁷ From 1985, lens sparing radiotherapy (LSRT)⁸ became the treatment of choice for eyes with Reese Ellsworth groups I–III disease as this method minimised the ocular surface and anterior segment complications associated with whole eye irradiation. Anterior tumours outside the lens sparing beam were treated with focal treatment (usually cryotherapy) to maximise the use of this technique. Both WERT and LSRT were used as secondary treatments over the study period for patients who had failed primary focal treatment. All external beam radiotherapy was administered in 20 or more fractions under general anaesthesia as described in our earlier publications.^{7, 8} The follow up schedule post-radiotherapy included examination under anaesthesia 1 month after the completion of treatment followed by examinations at 3 monthly intervals for the first post treatment year. Patients who had focal treatment of pre-equatorial tumours and who received lens sparing radiotherapy were examined approximately half way through their radiotherapy cycle to ensure that their anterior tumours were controlled. We then performed examinations at longer intervals according to the level of tumour control in the individual patient. In the early 1990s, before the widely accepted transition from external beam radiotherapy to chemotherapy as the preferred primary treatment for tumours unsuitable for focal treatment, we treated some Reese Ellsworth group V eyes with a combination of radiotherapy and chemotherapy.⁹ From the mid-1990s onwards, chemotherapy (using a triple drug protocol consisting of vincristine, etoposide, and carboplatin), in conjunction with focal therapy, became the standard primary treatment for such tumours. The follow up schedule for chemotherapy patients included examination under anaesthesia after every two cycles of chemotherapy until the end of the treatment regimen, after which examinations took place at longer intervals according to the level of tumour control. Chemotherapy using the triple drug protocol was used throughout the study period as an important secondary treatment for patients failing focal treatment and external beam radiotherapy. Second line chemotherapy using other drug combinations was also used when primary chemotherapy failed to

achieve tumour control or to treat new tumours. Both chemotherapy and external beam radiotherapy were designated as non-focal treatments in this study. Patients with inactive disease were followed with examinations under anaesthesia at 3 monthly intervals until the age of 1 year after which the follow up interval was increased to 4 months in years 2 and 3, and 6 months thereafter. From the age of 4 years, cooperative children were examined awake in the clinic. Patients with inert ocular tumours and no sequelae of therapy requiring ongoing treatment were discharged from the ocular oncology service by age 7 years. Owing to the ongoing risk of second tumours the follow up would be continued in the paediatric oncology service (JEK) until the age of 16 years.

Data recorded

The data abstracted from the case notes included baseline demographic variables. Baseline ocular variables included the laterality, visual acuity in the eye (if measured), intraocular pressure (if measured), presence of anterior segment tumour involvement including iris neovascularisation and tumour deposits, and posterior segment findings. Baseline tumour variables included the diagnosis type (sporadic, familial, or 13q deletion), the number, location, and size of individual discrete intraretinal tumours. Also recorded were the presence or absence and the extent of intravitreal and subretinal tumour seeds. Each affected eye was grouped according to the Reese Ellsworth classification (Table 1).¹⁰ Treatment variables included any focal or non-focal treatments administered as primary or secondary treatments. At follow up, the outcome variables recorded were: primary treatment failures (failure of the primary treatment to control growth of the original tumour(s) or a relapse or recurrence of the original tumour(s) after an initial favourable response), new tumours (development of new tumours not noted at baseline examination), enucleation of the study eye, death of the patient (from tumour or treatment related causes), and disease remission (study eyes with inactive tumours that did not require enucleation at the last follow up visit). We also examined outcome variables including the development of vitreous haemorrhage, retinal detachment, and clinically significant cataract requiring lens extraction surgery. Also recorded were the total duration of follow up and the time intervals between the initial baseline examination and each evaluated outcome.

RESULTS

There were 132 patients identified as eligible for the study. Complete follow up data were available on 107 patients (81%), although we were able to ascertain outcome information on most of the remaining 25 individuals. Our analysis was conducted on the patients on whom we had complete data.

Data presentation

Table 1 summarises the patient demographics, baseline findings, Reese Ellsworth group and primary treatment methods employed for all the study patients. Table 2 cross tabulates the primary treatment in relation to their Reese Ellsworth grouping. Table 3 summarises the failures after primary treatment. This table cross tabulates the secondary treatment method with the primary conservative therapy in ascending order of Reese Ellsworth score and Table 4 presents the outcomes in patients requiring secondary treatments. Kaplan-Meier plots with 95% Greenwood confidence intervals of the estimated probability of new tumour development over time and of the estimated probability of primary treatment failure over time were constructed (Figs 1 and 2). In each case the “survival” time was taken as the time

Table 1 Baseline demographics of study cohort

		Number	%
Sex	Male	61	57
	Female	46	43
Age	Median (months)	8.4 (SD 10.1)	
	Range (months)	0.2–44.0	
Diagnosis	Sporadic	97	91
	Familial	10	9
Ophthalmic follow up	Mean (months)	44.3 (SD 20.5)	
	Range (months)	8.1–114	
Laterality	Right	50	47
	Left	57	53
Reese Ellsworth classification	I	15	14
	II	7	6.5
	III	56	52
	IV	8	7.5
	V	21	20
Tumour(s) location	Between optic disc and posterior pole	38	36
	Between posterior pole and equator	72	67
	Anterior to equator	62	58
	Confluent tumour	1	
	Subretinal tumour seeds	4	3.7
Primary treatment	Vitreous tumour seeds	14	13
	Cryotherapy	15	14
	Brachytherapy	4	3.7
	Chemotherapy	11	10
	LSRT	40	37
	WERT	31	29
	Diode laser chemothermotherapy (CTT)	1	0.9
	Combined chemotherapy and radiotherapy	3	2.8
	Combined xenon arc and cryotherapy	1	0.9
	Combined cryotherapy and ¹²⁵ I plaque	1	0.9

that the patient suffered the “survival event” (developed a new tumour, or primary treatment failed) or the follow up time if the patient did not suffer an event.

Baseline findings

The numbers of males and females and of right and left eyes were similar. The median age was 8.4 months (range 0.2–44.0, SD 10.1 months). The median ophthalmic follow up was 44.3 months (range 8.1–114, SD 20.5 months). All patients remained on long term paediatric oncology follow up as described above and all but three of the study patients had a minimum of 3 years’ follow up by the one or more members of the team. The majority of the study population was white (87%). Ninety seven patients (91%) had sporadic disease, 10 (9%) had familial disease. No patient had raised intraocular pressure, iris neovascularisation, or anterior segment tumour in their study eye. Fifteen patients (14%) had Reese Ellsworth group I, seven (6.5%) patients had group II, 56 (52%) had group III, eight (7.5%) patients had group IV, and 21 patients (20%) had group V disease in the remaining eye. The number of tumours ranged from one to six. One patient had confluent tumour, 38 (36%) had tumours between the optic disc and

posterior pole, 72 (67%) had tumours between the posterior pole and the equator, and 62 (58%) had tumours anterior to the equator. Four patients had subretinal seeds and 14 had vitreous tumour seeds. Snellen visual acuities were available in only 10 of the patients and ranged from hand movements to 6/6 (Table 1).

Primary treatment

Fifteen patients (14%) underwent cryotherapy, four (3.7%) radioactive plaque brachytherapy, 11 (10%) chemotherapy, and 40 (37%) lens sparing external beam radiotherapy. Seven patients in the LSRT group also had adjuvant cryotherapy to anterior tumours in the first month after baseline examination. Thirty one patients (29%) received whole eye external beam radiotherapy, three patients (2.8%) received combined chemotherapy and external beam radiotherapy, and one patient (0.9%) received CTT. Two underwent primary combined focal treatment. The 29 patients with Reese-Ellsworth group IV or V disease were treated with primary chemotherapy or external beam radiotherapy or a combination of both (Table 2).

Table 2 Primary conservative treatment method in relation to Reese Ellsworth group

Reese-Ellsworth groups	Cryotherapy (n=15)	Plaque (n=4)	Chemotherapy (n=11)	LSRT (n=40)	WERT (n=31)	Xenon+cryotherapy (n=1)	CTT (n=1)	Plaque+cryotherapy (n=1)	Chemotherapy+WERT (n=3)
I (n=15)	3	0	1	11	0	0	0	0	0
II (n=7)	0	0	1	5	1	0	0	0	0
III (n=56)	12	4	5	21	11	1	0	1	1
IV (n=8)	0	0	0	3	5	0	0	0	0
V (n=21)	0	0	4	0	14	0	1	0	2

LSRT = lens sparing radiotherapy, WERT = whole eye radiotherapy, Plaque = plaque brachytherapy, Xenon+cryotherapy = combined indirect xenon arc photocoagulation and cryotherapy, CTT = chemothermotherapy. Initial treatment method for the retinoblastoma(s) in the study eye.

Table 3 Secondary treatment method in relation to primary treatment and Reese Ellsworth score

Patient	Reese Ellsworth group	Age at baseline (months)	Follow up (months)	Primary treatment	Primary treatment failure	New tumours	Type of secondary treatment	Outcome remission/enucleation
22	1	7	27	Chemotherapy	Yes	Yes	Cryotherapy, LSRT	Remission
27	1	2	58	LSRT	No	Yes	Cryotherapy, plaque	Remission
36	1	1	50	LSRT	Yes	No	Plaque	Remission
40	1	1	67	LSRT	No	Yes	Cryotherapy	Remission
4	2	3	18	Chemotherapy	No	Yes	Cryotherapy	Remission
8	2	21	15	WERT	Yes	No	Plaque	Remission
6	3	3	46	Cryotherapy	No	Yes	Cryotherapy, LSRT	Remission
31	3	12	83	Plaque + cryotherapy	Yes	No	Cryotherapy	Remission
42	3	3	26	Chemotherapy	Yes	Yes	Cryotherapy, plaque, chemothermotherapy	Remission
44	3	3	74	Cryotherapy	Yes	No	Cryotherapy	Remission
49	3	3	48	LSRT	No	Yes	Cryotherapy	Remission
54	3	16	41	LSRT	No	Yes	Cryotherapy	Remission
56	3	6	36	WERT	Yes	No	Xenon and cryotherapy, plaque	Remission
60	3	16	32	LSRT	No	Yes	Cryotherapy	Remission
66	3	33	75	Cryotherapy	Yes	Yes	Plaque WERT	Remission
68	3	5	40	LSRT	No	Yes	Cryotherapy	Remission
71	3	8	40	LSRT	Yes	No	Cryotherapy, plaque	Remission
74	3	11	44	Cryotherapy	Yes	No	Cryotherapy, plaque	Remission
81	3	6	41	Xenon + cryotherapy	Yes	No	Cryotherapy, LSRT	Remission
89	3	4	69	LSRT	No	Yes	Cryotherapy, plaque	Remission
92	3	6	48	LSRT	Yes	Yes	Cryotherapy, plaque	Remission
96	3	12	48	Cryotherapy	Yes	No	Cryotherapy, plaque	Remission
97	3	13	26	Cryotherapy	Yes	No	Plaque, chemotherapy	Remission
100	3	4	22	Cryotherapy	Yes	No	Cryotherapy, plaque	Remission
101	3	22	48	LSRT	Yes	Yes	Plaque, iridium wire	Remission
102	3	5	50	LSRT	No	Yes	Cryotherapy, plaque	Remission
103	3	6	73	WERT	No	Yes	Cryotherapy	Remission
107	3	4	63	WERT	No	Yes	Cryotherapy	Remission
45	4	7	41	WERT	No	Yes	Cryotherapy, plaque	Remission
9	5	16	13	Chemotherapy	Yes	No	Cryotherapy, plaque	Remission
12	5	6 days	39	Chemotherapy	No	Yes	Cryotherapy	Remission
16	5	7	72	WERT	Yes	No	Cryotherapy	Remission
23	5	1	73	WERT	Yes	Yes	Chemotherapy, plaque	Enucleation
53	5	44	34	WERT	Yes	No	Cryotherapy, plaque	Enucleation
57	5	34	86	Chemotherapy + WERT	Yes	No	Cryotherapy, plaque, chemotherapy	Remission
72	5	18	24	Chemotherapy	Yes	Yes	Cryotherapy, WERT	Remission
79	5	29	35	WERT	No	Yes	Cryotherapy	Remission
86	5	8	60	WERT	Yes	Yes	Cryotherapy, plaque	Enucleation
93	5	35	70	WERT	Yes	No	None	Enucleation
99	5	12	58	WERT	Yes	No	Chemotherapy, iridium wire, plaque, intravitreal thiopeta	Enucleation

LSRT = lens sparing radiotherapy, WERT = whole eye radiotherapy, plaque = radioactive plaque brachytherapy, iridium wire = iridium-192 plaque brachytherapy for vitreous base recurrence, xenon+ cryotherapy = combined indirect xenon arc photocoagulation and cryotherapy.

Primary treatment failures and new tumours

Forty patients (37%) had secondary treatments for primary treatment failures and/or new tumours. All these patients had secondary focal treatments and in addition 12 patients

(11%) received secondary non-focal treatments (chemotherapy and/or radiotherapy) to control their tumours (Table 3). There were 25 primary treatment failures (23%). All patients who failed primary treatment did so within 31.8 months of

Table 4 Outcomes of secondary conservative treatment

Outcomes of treatments evaluated in this study	Cryotherapy (n=15)	Plaque (n=4)	Chemotherapy (n=11)	LSRT (n=40)	WERT (n=31)	Xenon+cryotherapy (n=1)	CTT (n=1)	Plaque+cryotherapy (n=1)	Chemotherapy+WERT (n=3)
New tumours (n=24)	3	0	5	10	6	0	0	0	0
Primary treatment failures (n=25)	6	0	4	4	8	1	0	1	1
Enucleation (n=5)	0	0	0	0	5	0	0	0	0
Death (n=8)	1	0	1	1	5	0	0	0	0
Cataract surgery (n=24)	0	0	0	1	20	0	0	0	3
Vitreous haemorrhage (n=4)	0	0	0	1	3	0	0	0	0
Retinal detachment (n=4)	0	0	1	1	1	0	0	0	1

LSRT = lens sparing radiotherapy, WERT = whole eye radiotherapy, Plaque = plaque brachytherapy, Xenon+cryotherapy = combined indirect xenon arc photocoagulation and cryotherapy, CTT = chemothermotherapy. Initial treatment method for the retinoblastoma(s) in the study eye.

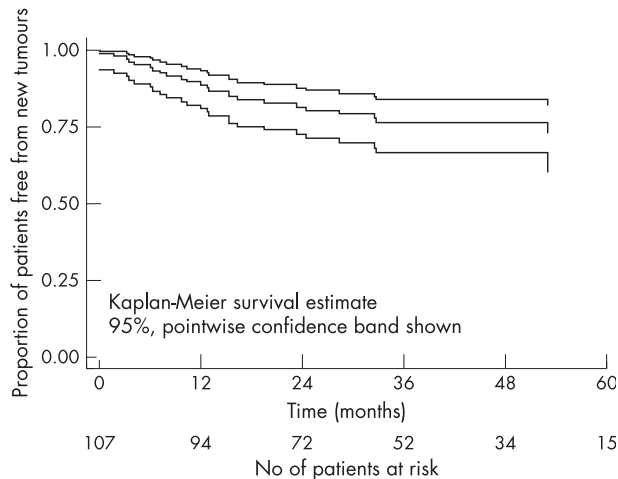

Figure 1 Kaplan-Meier estimate of cumulative new tumour free survival in 107 children with bilateral retinoblastoma treated by primary enucleation of the worse eye and primary conservative treatment of the better eye.

the baseline examination. Twenty four patients (23%) developed new tumours. All patients who developed new tumours did so within 53.0 months of the baseline examination (Table 4).

Enucleation and death

Five patients (4.6%) each had their only eye enucleated after failure of globe conserving treatment. All these patients had Reese Ellsworth group V disease. Enucleation was advised for one further patient after failure of conservative treatment but the operation was refused and this child was subsequently lost to follow up. The remaining patients were in remission at the time of their last follow up/death. A total of eight patients (7.5%) died from retinoblastoma related causes. Two patients died from extraocular spread of retinoblastoma. Five patients (4.5%) died from ectopic intracranial retinoblastoma. One patient died from acute myeloid leukaemia after undergoing chemotherapy as the primary treatment.

Anatomical outcome

Twenty four patients (22%) developed clinically significant cataract for which lens extraction surgery was indicated. Twenty of these patients had undergone WERT and three had undergone combined chemotherapy and WERT, either as primary or secondary treatments. One patient had primary LSRT and a secondary cobalt plaque brachytherapy. Four patients (3.7%) with eyes in Reese Ellsworth groups IV and V developed vitreous haemorrhage during the course of their treatment. Three of these patients were in Reese Ellsworth group V at diagnosis and subsequently lost their only eye (patients 23, 53, 86). The fourth patient with a Reese Ellsworth group 3 eye underwent primary LSRT with adjuvant cryotherapy and then developed vitreous haemorrhage despite adequate tumour control. Four (3.7%) patients developed retinal detachment. All the retinal detachments were stable and did not require vitreoretinal surgery.

DISCUSSION

The main objective of retinoblastoma treatment is to preserve life, but with the 3 year survival rate of around 90%,^{1,2} every attempt is also made to preserve the patient's eye(s) and some degree of useful vision. In recent years the management approach in London has been to assess each eye on its individual merits, and enucleation is no longer performed in a bilateral case solely because an eye is the worse affected of

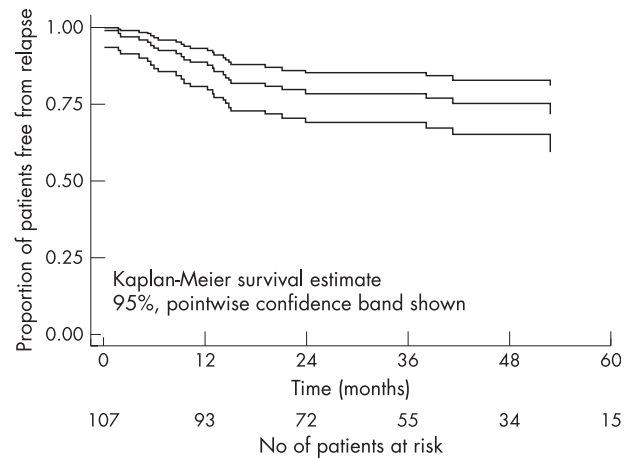

Figure 2 Kaplan-Meier estimate of cumulative primary treatment failure free survival of 107 children with bilateral retinoblastoma treated by primary enucleation of the worse eye and primary conservative treatment of the better eye.

the two. Routine enucleation of the worse eye and conservative therapy of the better was abandoned because of a significant relapse rate in the so called "better eye." This policy was endorsed by the discovery that, when both eyes received conservative treatment, what had been thought to be the worse eye was sometimes the only one retained. Bilateral retinoblastoma occurs in 1:60 000 live births,¹ constituting approximately 35% of all cases. As we found in our study, almost all cases involving both eyes present within the first 3 years of life. With modern treatment, retinoblastoma has an excellent 3 year survival rate. Children with bilateral retinoblastoma, however, have been shown in later life to have a 300-fold increased risk of developing bone and soft tissue sarcoma, a 100-fold increased risk of malignant melanoma, and a 24-fold increased risk for brain cancer.⁴ Patients who had undergone external beam radiotherapy were at threefold increased risk compared to those not treated by radiotherapy as well as having a 90% risk of orbital deformities.¹¹ The mortality risk from chemotherapy has not yet been quantified.

Sanders¹ examined the retinoblastoma demographics in the United Kingdom. He noted a general trend towards conservative treatment with 73% of bilateral retinoblastoma patients retaining one eye in the 1960s compared to 83% in the 1970s. In Migdal's³ series of bilateral retinoblastoma from our service, 65% had one and 22% had both eyes enucleated but 50% of his cohort retained a visual acuity of 6/12 or better. The bilateral RB patients in the present study had lost one eye at the beginning of their treatment; therefore all treatments were focused from the start on the goal of retaining a useful eye. The questions we had to ask ourselves were how far should the clinician attempt conservative treatment in this genetically susceptible group, what impact did this have on our young patients' quality of life, and how much did the eyes we salvaged see? Moreover, did we jeopardise the patients' survival in our aggressive conservative treatment of their remaining eye? The globe preservation rate of 95% that we achieved compared well with historical controls.⁷⁻⁹ If we consider the individual primary treatments supplemented, where necessary, by secondary therapy, all therapeutic modalities except for WERT showed a 100% salvage rate. Even for WERT the globe preservation rate was 84%. Given that LSRT was available for most of the study period and that patients selected for WERT would be biased for more advanced disease, this compares well with the previous published value (80%) reported from our centre.⁷

Considering the results for group V eyes with aggressive conservative treatment, our eye preservation rate was 76% (16/21) in this study compared with own previous published value of 66%,⁹ and only 47% in a more recent study using chemoreduction and focal therapy.¹² It was also reassuring to note that our 3 year survival rate of 95% (99/104) was comparable with previous published results. Most of the deaths resulted from ectopic intracranial retinoblastoma, the incidence of which was 4.5% in the current cohort compared with 2.3%¹³ in our published study addressing specifically ectopic intracranial retinoblastoma. We did, however, record two deaths caused by disseminated metastatic disease after the patients had undergone multiple globe saving procedures. In one patient delayed enucleation may have been contributory though we do not know at what earlier stage removal of the eye might have produced a happier outcome. The second patient is thought to have died from metastatic spread from the already enucleated first eye. Although we were able to control the disease in the remaining eye, the enucleated globe had adverse histology but was managed before our now established practice of giving adjuvant chemotherapy in such cases.¹⁴ It was also a cause for concern that, given the current widespread use of chemotherapy as the first line treatment for all tumours that were unsuitable for focal treatment, one of our patients died from acute myeloid leukaemia possibly induced by etoposide.¹⁵ We found, as did Bechrakis¹⁶ and Gallie,¹⁷ that chemotherapy alone was less powerful than external beam radiation to control tumour growth. Often, despite good initial response, focal reactivation occurred either during or, more often, after cessation of chemotherapy and this necessitated secondary treatment. Our results of 36% primary treatment failures and 45% new tumours in the chemotherapy group served to highlight the frequent need for additional focal therapy in this group, and recent work from Shields *et al*¹⁸ and our own unit¹⁹ have identified risk factors for relapse after primary chemotherapy. Shields *et al*¹² reported a 5 year globe preservation rates of 85% in groups I–IV eyes and only 47% in group V eyes with chemotherapy in conjunction with radiation or focal treatments. These findings supported the findings of Bechrakis and coworkers¹⁶ that histologically active tumour was still present after chemotherapy.

A significant number of our patients underwent multiple treatments resulting in cataract, serous and tractional retinal detachment, ischaemic maculopathy, optic neuropathy, and vitreous haemorrhage. All the treatments used could induce morbidity. Cryotherapy frequently caused significant ocular discomfort, conjunctival chemosis, and anterior segment inflammation. Used to excess it can occasionally produce serous retinal detachment leading to pigment fallout at the macula when employed on the temporal side. Diode laser chemothermotherapy was employed mostly for posterior tumours where parafoveal scars and macular traction can affect central vision. Plaque brachytherapy used as the sole treatment rarely produces significant side effects but employed as a secondary, salvage therapy can have quite a severe adverse influence on vision, a finding also supported by Shields *et al*.²⁰ We found that previous chemotherapy and especially previous external beam radiotherapy or worse still, both, led to potentiation of the radiation effect and, in turn, to localised ischaemia. This effect was most noticeable as localised vitreous haemorrhage when peripheral lesions were treated and rarely had any major effect on central vision except, perhaps, for tumours located superiorly. In the rare instances when we were obliged to use plaque salvage for posterior retinoblastomas, radiation maculopathy and ischaemic optic neuropathy were important and visually destructive sequelae of the radio-potentiation effect. In London, we have always tried to avoid using plaques behind the equator but

we found this policy particularly important after previous chemotherapy or radiotherapy.

In our salvage as in our primary treatment strategies we have always taken account of the long term risks, particularly in this genetically susceptible population with bilateral disease. Although chemotherapy was believed to lower the incidence of second tumours, the risk of leukaemia¹⁵ induced by etoposide was very real as shown by one death from acute myeloid leukemia in our cohort. We learned that, when considering the use of multiple chemotherapeutic and radioactive interventions, it is extremely important to consider not only the visual potential of the eye but also the risk of persistent drug and radiation resistant tumour leading to metastatic disease.

With the current shift of therapeutic strategy towards chemotherapy and multiple salvage treatments it has become more than ever essential that children be managed in a tertiary referral centre equipped and experienced in the full repertoire of retinoblastoma treatments. The adoption of chemotherapy in preference to external beam radiotherapy as the primary treatment method has increased rather than reduced the need for focal treatments in our centre. We were encouraged to find that we have salvaged the great majority of these only eyes with no apparent detrimental effect on the patients' survival. It will be some time, however, before we know exactly how well these children will see compared with the generation treated by older methods, albeit with their own morbidities. Only then will we be fully able to judge expertly when the local and systemic adverse effects of multiple therapies may outweigh their advantages with regard to long term quality of life.

Authors' affiliations

V Lee, J L Hungerford, F Ahmed, Ocular Oncology Service, St Bartholomew's and Moorfields Eye Hospital London, UK
C Bunce, Medical Statistics, Research and Development, Moorfields Eye Hospital, London, UK
J E Kingston, Department of Paediatric Oncology, St Bartholomew's Hospital, London, UK
P N Plowman, Department of Radiotherapy, St Bartholomew's Hospital, London, UK

The authors have no financial or proprietary interest in any of the materials used in this study.

REFERENCES

- Sanders BM**, Draper GJ, Kingston JE. Retinoblastoma in Great Britain 1969–1980: incidence, treatment and survival. *Br J Ophthalmol* 1988;**72**:576–83.
- Shields JA**, Shields CL. Current management of retinoblastoma. *Mayo Clin Roc* 1994;**69**:550–6.
- Migdal C**. Bilateral retinoblastoma: the prognosis for vision. *Br J Ophthalmol* 1983;**67**:592–5.
- Eng C**, Li FP, Abramson D, *et al*. Mortality from second tumours among long-term survivors of retinoblastoma. *J Natl Cancer Inst* 1993;**85**:1121–8.
- Madreperla SA**, Hungerford JL, Dougherty D, *et al*. Treatment of retinoblastoma vitreous base seeding. *Ophthalmology* 1998;**105**:120–4.
- Murphree AL**, Villablanca JG, Deegan III WF, *et al*. Chemotherapy plus local treatment in the management of intraocular retinoblastoma. *Arch Ophthalmol* 1996;**114**:1348–56.
- Hungerford JL**, Toma NMG, Plowman PN, *et al*. External beam radiotherapy for retinoblastoma: I Whole eye technique. *Br J Ophthalmol* 1995;**79**:109–11.
- Toma NMG**, Hungerford JL, Plowman PN, *et al*. External beam radiotherapy for retinoblastoma: II Lens sparing technique. *Br J Ophthalmol* 1995;**79**:112–17.
- Kingston JE**, Hungerford JL, Madreperla SA, *et al*. Results of combined chemotherapy and radiotherapy for advanced intraocular retinoblastoma. *Arch Ophthalmol* 1996;**114**:1339–43.
- Ellsworth RM**. Retinoblastoma. *Mod Probl Ophthalmol* 1977;**18**:94–100.
- Imhof SM**, Hofman P, Tan KE. Quantification of lacrimal function after D shaped field irradiation for retinoblastoma. *Br J Ophthalmol* 1993;**77**:482–4.
- Shields CL**, Honavar SG, Meadows A, *et al*. Chemoreduction plus focal therapy for retinoblastoma: factors predictive of need for treatment with external beam radiotherapy or enucleation. *Am J Ophthalmol* 2002;**133**:657–64.
- Kingston JE**, Plowman PN, Hungerford JL. Ectopic intracranial retinoblastoma in childhood. *Br J Ophthalmol* 1985;**69**:742–8.

- 14 **Olver JM**, McCartney ACE, Kingston J, et al. Histological indicators of the prognosis for survival following enucleation for retinoblastoma. In: Bornfeld N, Gragoudas ES, Hopping W, eds. *Tumors of the eye. Proceedings of the International Symposiums in 1987 and 1989*. Amsterdam: Kugler, 1991:59-67.
- 15 **Winick NJ**, Mckenna RW, Shunter JJ, et al. Secondary acute myeloid leukemia in children with acute lymphoblastic leukemia treated with ectoposide. *Clin Oncol* 1993;**11**:209-17.
- 16 **Bechrakis NE**, Bornfeld N, Schueler A, et al. Clinicopathologic features of retinoblastoma after primary chemoreduction. *Arch Ophthalmol* 1998;**116**:887-93.
- 17 **Gallie BL**, Budning A, Deboer G et al. Chemotherapy with focal therapy can cure intraocular retinoblastoma without radiotherapy. *Arch Ophthalmol* 1996;**114**:1321-8.
- 18 **Shields CL**, Honavar SG, Shields JA, et al. Factors predictive of recurrence of retinal tumors, vitreous seeds, and subretinal seeds following chemoreduction for retinoblastoma. *Arch Ophthalmol* 2002;**120**:460-4.
- 19 **Gombos DS**, Kelly A, Coen PG, et al. Retinoblastoma treated with primary chemotherapy: the significance of tumour size, location and age. *Br J Ophthalmol* 2002;**86**:80-3.
- 20 **Shields CL**, Shields JA, Cater J, et al. Plaque radiotherapy for retinoblastoma: long-term tumor control and treatment complications in 208 tumors. *Ophthalmology* 2001;**108**:2116-21.

What's in the next issue

Future content

See which articles have just been accepted for publication and preview the table of contents for the next issue a month before it is published

www.bjophthalmol.com



Globe conserving treatment of the only eye in bilateral retinoblastoma

V Lee, J L Hungerford, C Bunce, et al.

Br J Ophthalmol 2003 87: 1374-1380

doi: 10.1136/bjo.87.11.1374

Updated information and services can be found at:

<http://bjo.bmj.com/content/87/11/1374.full.html>

These include:

References

This article cites 18 articles, 13 of which can be accessed free at:

<http://bjo.bmj.com/content/87/11/1374.full.html#ref-list-1>

Article cited in:

<http://bjo.bmj.com/content/87/11/1374.full.html#related-urls>

Email alerting service

Receive free email alerts when new articles cite this article. Sign up in the box at the top right corner of the online article.

Topic Collections

Articles on similar topics can be found in the following collections

[Lens and zonules](#) (638 articles)
[Retina](#) (1207 articles)
[Paediatrics](#) (274 articles)
[Vitreous](#) (124 articles)

Notes

To request permissions go to:

<http://group.bmj.com/group/rights-licensing/permissions>

To order reprints go to:

<http://journals.bmj.com/cgi/reprintform>

To subscribe to BMJ go to:

<http://group.bmj.com/subscribe/>