









OPEN ACCESS

Combining retinal and choroidal microvascular metrics improves discriminative power for diabetic retinopathy

Bingyao Tan ^{1,2,3}, Nicole-Ann Lim,^{1,4} Rose Tan,^{1,5} Alfred Tau Liang Gan,¹ Jacqueline Chua ^{1,2,5,6}, Simon Nusinovi ^{1,6}, Chui Ming Gemmy Cheung ^{1,5,6}, Usha Chakravarthy,⁷ Tien Yin Wong ^{1,5,6}, Leopold Schmetterer ^{1,2,3,4,6,8}, Gavin Tan^{1,5,6}

► Additional supplemental material is published online only. To view, please visit the journal online (<http://dx.doi.org/10.1136/bjophthalmol-2021-319739>).

¹Singapore Eye Research Institute, Singapore

²SERI-NTU Advanced Ocular Engineering (STANCE) Program, Singapore

³School of Chemical and Biomedical Engineering, Nanyang Technological University, Singapore

⁴Department of Ophthalmology, Yong Loo Lin School of Medicine, Singapore

⁵Singapore National Eye Centre, Singapore

⁶Academic Clinical Program, Duke-NUS Medical School, Singapore

⁷School of Medicine, Dentistry and Biomedical Sciences, Queen's University Belfast, Belfast, UK

⁸Department of Clinical Pharmacology, Medical University of Vienna, Vienna, Austria

Correspondence to

Dr Gavin Tan, Singapore Eye Research Institute, Singapore 169856, Singapore; gavin.tan@singhealth.com.sg

Received 26 May 2021

Accepted 13 January 2022

Published Online First

9 February 2022



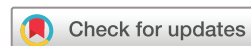

© Author(s) (or their employer(s)) 2023. Re-use permitted under CC BY. Published by BMJ.

To cite: Tan B, Lim N-A, Tan R, et al. *Br J Ophthalmol* 2023;**107**:993–999.

ABSTRACT

Purpose To use optical coherence tomography angiography (OCTA) parameters from both the retinal and choroidal microvasculature to detect the presence and severity of diabetic retinopathy (DR).

Method This is a cross-sectional case–control study. OCTA parameters from retinal vasculature, fovea avascular zone (FAZ) and choriocapillaris were evaluated from 3×3 mm² fovea-centred scans. Areas under the receiver operating characteristic (ROC) curve were used to compare the discriminative power on the presence of diabetes mellitus (DM), the presence of DR and need for referral: group 1 (no DM vs DM no DR), group 2 (no DR vs any DR) and group 3 (non-proliferative DR (NPDR) vs proliferative DR (PDR)).

Results 35 eyes from 27 participants with no DM and 132 eyes from 75 with DM were included. DR severity was classified into three groups: no DR group (62 eyes), NPDR (51 eyes), PDR (19 eyes). All retinal vascular parameters, FAZ parameters and choriocapillaris parameters were strongly altered with DR stages ($p < 0.01$), except for the deep plexus FAZ area ($p = 0.619$). Choriocapillaris parameters allowed to better discriminate between no DM versus DM no DR group compared with retinal parameters (areas under the ROC curve = 0.954 vs 0.821, $p = 0.006$). A classification model including retinal and choroidal microvasculature significantly improved the discrimination between DR and no DR compared with each parameter separately ($p = 0.029$).

Conclusions Evaluating OCTA parameters from both the retinal and choroidal microvasculature in 3×3 mm scans improves the discrimination of DM and early DR.

INTRODUCTION

Diabetic retinopathy (DR) is a microvascular ocular complication of diabetes mellitus (DM), and a leading cause of blindness in working age population.^{1–4} The diabetes population globally is estimated to reach 366 million in 2030, with 34.6% having DR, and 7% having vision-threatening DR.^{5,6} The current classification and staging systems of DR (eg, modified Airlie House/Early Treatment Diabetic Retinopathy Study (ETDRS)⁷ or International Classification⁸) are largely based on examination of changes in the retinal vasculature since these vessels can be easily observed on ophthalmoscopy and colour fundus photography.

However, with a new understanding of the pathophysiology and new imaging technology, these DR classification systems may need updates and revision.⁹

Optical coherence tomography angiography (OCTA) has been used to detect retinal microvascular abnormalities associated with DR, such as enlarged and noncircular foveal avascular zone, capillary dropout and high vessel tortuosity,^{10–19} and is well poised to be added as a tool to aid classification of DR. OCTA has the advantages over traditional imaging modalities such as fluorescein angiography (FA) and indocyanine green angiography (ICGA) by being non-invasive and dye injection free, fast and can resolve vascular plexuses in individual layers.^{20,21}

Choroidal vascular changes such as choroidal infarcts have long been described in eyes with DR,^{22–25} but these are infrequently quantified clinically or used to determine the severity of DR. Visualising choriocapillaris with FA and ICGA is difficult because of insufficient optical resolution along with limited depth information.^{26,27} Newer swept-source OCTA (SS-OCTA) systems with 1060 nm wavelength now enable choriocapillaris visualisation by precisely segmenting this monolayer plexus underneath Bruch's membrane.^{28–31} Using such SS-OCTA systems, the choriocapillaris can be characterised by a dense capillary network interspace by flow deficits (FD), also called flow voids. Recent studies have demonstrated choriocapillaris flow impairment in patients with DM with and without DR using commercial OCTA systems.^{11,16,32–35} Rosen described the FD size and number relationship into a power law distribution, whose parameters are altered in different DR severities.³⁶

However, it is unknown if combining measures of the retinal and choroidal microvasculature would increase the discriminative ability of OCTA for DM and DR. The objective of our current study was to (1) evaluate retinal and choroidal microvascular parameters measured using an SS-OCTA system in patients with DM and stages of DR, and (2) to determine whether their combination could better detect the presence and severity of DR.

METHODS

Study participants

We conducted a cross-sectional study. For this analysis, we compared SS-OCTA measures in

three groups to evaluate the discriminative power of the OCTA metrics on the presence of DM, the presence of DR and need for referral: group 1 (no DM vs DM no DR), group 2 (no DR vs any DR) and group 3 (non-proliferative DR (NPDR) vs proliferative DR (PDR)).

The study was performed from April 2018 to July 2019 in a single tertiary eye centre, the Singapore National Eye Center, Singapore. Written informed consent was obtained from all participants. For DM participants, the inclusion criteria were patients aged ≥ 21 years old with type 2 diabetes > 5 years duration, while the non-DM population included patients with no known DM. The severity of DR was assessed using two field fundus photography and the ETDRS DR grading scale.⁷ Exclusion criteria were glaucoma, age-related macular degeneration, significant media opacity or diabetic macula oedema. Inclusion criteria for the control participants were no self-reported history of diabetes and evidence of ocular pathology, including glaucoma, age-related macular degeneration or media opacity. IOL Master700 measured the axial eye length, and eyes longer than 26.5 mm were excluded.

This study followed the Strengthening the Reporting of Observational Studies in Epidemiology (STROBE) reporting guideline.

Optical coherence tomography angiography

We used a prototype SS-OCTA system (PlexElite 9000, Zeiss Meditec, Dublin, California, USA) with a wavelength scanning laser ($\lambda_c = 1050$ nm) as the light source. The system operation speed is dependent on the scanning rate of the swept-source (100 000 Ascan/s), and the axial and lateral resolutions in tissue are 6.3 μm and 20 μm , respectively.

The same trained ophthalmic technician scanned all the participants. A 3 \times 3 mm² scanning protocol centred at the fovea was applied, and each data volume consists of 300 A-scans and 300 B-scans. Each B-scan was repeated four times to generate OCTA images using an optical microangiography algorithm.³⁷

Motion-related artefacts were minimised by an integrated line scanning ophthalmoscope eye tracker during data acquisition. A review software (Zeiss Meditec) provided automated segmentation of retinal layers and retinal pigment epithelium (RPE). A manual correction was applied for the improper automatic segmentation and choriocapillaris layers were segmented by a standard protocol developed by Spaide³⁶ (between 31 μm and 39 μm underneath RPE). Scans were excluded from further analysis if one or more of the following criteria were met: poor clarity images, weak local signals caused by obstacles such as vitreous floaters, and excessive motion artefacts.

The quantification flowchart is shown in online supplemental figure S1. To quantify the vascular components of the retinal circulation, we manually outlined the area of the foveal avascular zone (FAZ) of the superficial and deep vascular plexus FAZ and obtained FAZ size and perimeter. Two annulus masks (500 μm and 1000 μm) were generated around the superficial FAZ, and one annulus mask (500 μm) was generated around the deep FAZ.³⁸ Retinal angiograms were binarised by a global threshold, and the area with perfusion was set to 1 whereas the background was set to 0. Perfusion density in each annulus was calculated as the perfused area per total annulus area. The binarised perfusion map was consequently skeletonised (Matlab function: *bwmorph*) to shrink the vessel diameter down to 1 pixel, and vessel density in each annulus was calculated as the vessel length per total annulus area.

The extracted choriocapillaris angiograms were first compensated using its corresponding morphological images,³⁹ followed by a binarisation using a threshold of mean—SD.⁴⁰ The size (S_z) of each FD was computed, and a size-selective FD density FDD_{Th} was calculated as:

$$FDD_{Th} = \frac{\sum_{i=1}^N S_{z_i}}{\text{Total Imaged Area}} (S_z > Th)$$

Table 1 Characteristics of study participants by diabetes and DR status

Characteristic	Control (n=27)	No DR (n=32)	NPDR (n=29)	PDR (n=14)	P value
Male, No. (%)	15 (55.6)	22 (68.8)	21 (72.4)	11 (78.6)	0.41
Age, mean (SD), years	62.1 \pm 6.4	66.3 \pm 6.9	66.2 \pm 7.5	64.5 \pm 11.7	0.37
BMI	24.5 \pm 2.7	25.2 \pm 3.6	26.1 \pm 4.2	26.1 \pm 3.3	0.33
Hypertension, yes (%)	18 (66.7)	26 (81.3)	20 (69)	9 (90)	0.34
Systolic BP (SD), mm Hg	129.6 \pm 19.4	147.6 \pm 25.6	143.4 \pm 20.2	149.4 \pm 28.6	0.01*
Diastolic BP (SD), mm Hg	73.0 \pm 6.4	75.2 \pm 10.6	71.6 \pm 9.6	72.0 \pm 12.3	0.76
Diabetes duration (SD), years	NA	17.0 \pm 8.9	23.7 \pm 16.8	20.5 \pm 11.4	0.13
Haemoglobin A1c (SD), %	NA	7.0 \pm 1.0	8.4 \pm 1.7	8.6 \pm 1.7	0.001†
Creatinine (SD), $\mu\text{mol/L}$	NA	87.8 \pm 28.4	95.1 \pm 40.8	82.3 \pm 36.6	0.54
Serum glucose (SD), mmol/L	NA	9.2 \pm 4.3	11.0 \pm 5.0	11.7 \pm 4.1	0.21
Cholesterol (SD), mmol/L	NA	4.2 \pm 0.7	4.2 \pm 0.9	4.9 \pm 0.8	0.11
HDL cholesterol (SD), mmol/L	NA	1.2 \pm 0.2	1.2 \pm 0.3	1.3 \pm 0.4	0.52
Triglycerides (SD), mmol/L	NA	1.9 \pm 0.7	2.1 \pm 1.2	2.0 \pm 0.8	0.32
LDL cholesterol (SD), mmol/L	NA	2.5 \pm 0.7	2.4 \pm 0.6	2.9 \pm 0.8	0.05
Cholesterol ratio (SD)	NA	3.6 \pm 1.0	3.6 \pm 0.9	3.7 \pm 0.8	0.008‡
Axial eye length (SD), mm	NA	24.5 \pm 1.1	24.7 \pm 1.1	25.0 \pm 1.2	0.59

SI conversion factors: to convert cholesterol to mmol/L, multiply values by 0.0259.

Comparison was performed among diabetic groups.

Analysis of variance and post hoc Bonferroni comparing continuous variables and χ^2 test comparing categorical variables among study groups.

*Significant between control and PDR.

†Significant between no DR and PDR; NPDR and PDR.

‡Significant between no DR and NPDR; no DR and PDR.

BMI, body mass index; BP, blood pressure; DM, diabetes mellitus; DR, diabetic retinopathy; HDL, high-density lipoprotein; LDL, low-density lipoprotein; NPDR, non-proliferative diabetic retinopathy; PDR, proliferative diabetic retinopathy.

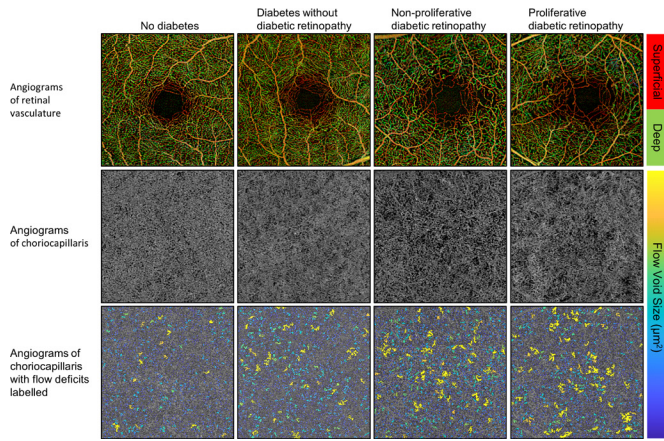

Figure 1 Representative images from different diabetic retinopathy severities.

where N was the number of FDs with size larger than T_h , which was set to $200 \mu\text{m}^2$, $400 \mu\text{m}^2$, $600 \mu\text{m}^2$, $800 \mu\text{m}^2$, respectively.⁴¹ The filter size was decided based on previous reports on high-resolution in-vivo⁴² and ex-vivo^{22 43} choriocapillaris images.

Statistical analysis

We compared retinal and choroidal microvascular metrics between three groups: group 1 (no DM vs DM no DR), group 2 (no DR vs any DR) and group 3 (NPDR vs PDR). A generalised estimating equation (GEE) was applied to adjust the inter-eye correlation when calculating the association between OCTA metrics and DR severities. Receiver-operating characteristic (ROC) curve analysis was performed to assess the accuracy of each OCTA metric in discriminating different groups and between all classes.^{34 44} GEE cannot be applied in areas under the ROC curve (AUC) where assuming independent observations.

CI and hypothesis tests comparing AUC were calculated using a non-parametric approach to estimate SEs that allowed for correlation of measurements within an individual where both eyes were included. Briefly, bootstrapping was performed with individuals as the resampling units and stratified by DR severity to ensure a representative distribution across the DR severity spectrum in each bootstrap sample.⁴⁵ All OCT metrics were preadjusted for age, gender and systolic blood pressure by using in place of the metrics, the residuals from a linear regression of each metric on these variables. The combined performance of OCT metrics was assessed by simultaneously including them as predictors in a logistic regression model and obtaining model predicted probabilities for each observation.

As the retinal and choriocapillaris metrics, especially five choriocapillaris metrics, were highly correlated with one another, we used principal components analysis to reduce them to fewer components that explain over 90% of the variation in the original metrics. Number of components were selected by inspecting scree plots—two components for choriocapillaris metrics were selected, respectively. These components were included in place of the metrics in a model evaluating the respective diagnostic accuracies of the retinal and choriocapillaris metrics. We reported all AUCs with their 95% CIs and considered $p < 0.05$ a statistically significant improvement in model accuracy.

RESULTS

Patient characteristics

A summary of participant characteristics is shown in table 1. The group with no DM with a mean age of 62.1 (6.4) years consisted of 27 participants who contributed a total of 35 eyes. In participants with DM the DR severity was classified into three groups: no DR (62 eyes from 32 patients), NPDR (51 eyes from 29 participants) and PDR (19 eyes from 14 participants). Higher HbA1c levels were associated with DR severity ($p = 0.001$). There was no difference in body mass index ($p = 0.33$), gender

Table 2 Quantitative metrics from retinal perfusion, FAZ and choriocapillaris

OCTA metrics	No DM	DM no DR	NPDR	PDR	P trend
Retina 500 μm annulus					
SCP perfusion density, %	28.21 \pm 1.79	26.24 \pm 2.52	25.04 \pm 3.29	23.33 \pm 4.40	<0.001
DCP perfusion density, %	18.17 (1.82)	18.48 (2.27)	17.11 (2.11)	16.07 (3.69)	0.003
SCP vessel density, %	21.39 \pm 1.51	18.48 \pm 2.27	17.11 \pm 2.12	16.07 \pm 3.69	<0.001
DCP vessel density, %	4.61 \pm 0.36	4.05 \pm 0.56	3.78 \pm 0.53	3.48 \pm 0.69	0.007
Retina 1000 μm annulus					
SCP perfusion density, %	28.38 \pm 1.46	26.47 \pm 2.12	25.32 \pm 2.72	24.26 \pm 4.44	<0.001
SCP vessel density, %	6.18 \pm 0.39	5.57 \pm 0.57	5.09 \pm 0.58	4.68 \pm 1.00	<0.001
Superficial FAZ					
Area, mm^2	0.30 \pm 0.13	0.25 \pm 0.09	0.32 \pm 0.12	0.33 \pm 0.10	<0.001
Perimeter, mm	2.16 \pm 0.50	2.26 \pm 0.46	2.88 \pm 0.94	2.97 \pm 0.63	<0.001
Deep FAZ					
Area, mm^2	1.29 \pm 0.43	1.25 \pm 0.46	1.24 \pm 0.70	1.70 \pm 0.82	0.619
Perimeter, mm	6.62 \pm 1.49	6.42 \pm 1.26	6.69 \pm 1.70	6.69 \pm 1.07	<0.001
Choriocapillaris flow voids density, %					
All	16.08 (0.58)	16.42 (1.05)	17.06 (0.94)	17.63 (1.03)	<0.001
>200 μm^2	14.43 (0.66)	15.89 (1.02)	16.53 (0.89)	17.17 (1.13)	<0.001
>400 μm^2	12.13 (0.80)	13.67 (1.02)	14.40 (0.88)	15.35 (1.44)	<0.001
>600 μm^2	10.24 (0.89)	12.61 (1.08)	13.39 (0.94)	14.46 (1.50)	<0.001
>800 μm^2	8.74 (0.94)	8.28 (1.43)	9.36 (1.34)	10.77 (1.72)	<0.001

DCP, deep capillary plexus; DM, diabetes mellitus; DR, diabetic retinopathy; FAZ, fovea avascular zone; NPDR, non-proliferative diabetic retinopathy; OCTA, optical coherence tomography angiography; PDR, proliferative diabetic retinopathy; SCP, superficial capillary plexus.

Table 3 Area under the receiver operating characteristic curve for DR severity classification

Parameter	AUC (95% CI)*			
	No DM vs DM no DR group 1	DR vs no DR group 2	PDR vs NPDR group 3	Multiclass†
Retinal OCTA metrics				
Retina 500 µm annulus				
SCP perfusion density, %	0.668 (0.530 to 0.805)	0.641 (0.561 to 0.722)	0.613 (0.444 to 0.782)	0.702 (0.626 to 0.778)
DCP perfusion density, %	0.730 (0.602 to 0.858)	0.743 (0.645 to 0.840)	0.638 (0.480 to 0.795)	0.782 (0.721 to 0.844)
SCP vessel density, %	0.688 (0.545 to 0.832)	0.633 (0.538 to 0.728)	0.558 (0.400 to 0.716)	0.697 (0.629 to 0.765)
DCP vessel density, %	0.729 (0.596 to 0.863)	0.724 (0.616 to 0.832)	0.617 (0.468 to 0.766)	0.773 (0.709 to 0.837)
Retina 1000 µm annulus				
SCP perfusion density, %	0.577 (0.442 to 0.712)	0.697 (0.611 to 0.783)	0.608 (0.427 to 0.789)	0.702 (0.619 to 0.785)
SCP vessel density, %	0.546 (0.440 to 0.653)	0.663 (0.560 to 0.765)	0.612 (0.415 to 0.809)	0.667 (0.577 to 0.758)
FAZ metrics				
Superficial area (mm ²)	0.626 (0.482 to 0.770)	0.678 (0.568 to 0.787)	0.574 (0.430 to 0.717)	0.606 (0.526 to 0.686)
Superficial perimeter (mm)	0.458 (0.315 to 0.600)	0.741 (0.662 to 0.820)	0.586 (0.477 to 0.696)	0.691 (0.618 to 0.764)
Deep area (mm ²)	0.568 (0.436 to 0.700)	0.520 (0.441 to 0.599)	0.701 (0.551 to 0.850)	0.627 (0.541 to 0.712)
Deep perimeter (mm)	0.546 (0.412 to 0.680)	0.551 (0.464 to 0.638)	0.534 (0.426 to 0.641)	0.533 (0.473 to 0.593)
Choriocapillaris flow deficits density, %				
All	0.579 (0.455 to 0.704)	0.768 (0.680 to 0.855)	0.690 (0.515 to 0.866)	0.762 (0.697 to 0.826)
>200 µm ²	0.853 (0.757 to 0.950)	0.751 (0.665 to 0.837)	0.685 (0.484 to 0.887)	0.834 (0.772 to 0.897)
>400 µm ²	0.840 (0.729 to 0.950)	0.753 (0.670 to 0.837)	0.699 (0.486 to 0.911)	0.832 (0.771 to 0.893)
>600 µm ²	0.912 (0.839 to 0.985)	0.748 (0.653 to 0.842)	0.709 (0.529 to 0.889)	0.855 (0.806 to 0.905)
>800 µm ²	0.654 (0.504 to 0.804)	0.788 (0.708 to 0.868)	0.755 (0.610 to 0.901)	0.758 (0.686 to 0.830)
Best one from each category‡	0.927 (0.865 to 0.989)	0.861 (0.800 to 0.922)	0.755 (0.630 to 0.880)	0.878 (0.840 to 0.916)
All parameters included§	0.993 (0.982 to 1.000)	0.907 (0.853 to 0.961)	0.816 (0.698 to 0.934)	0.892 (0.855 to 0.929)
AUC comparison*	z=1.91, p=0.056	z=2.18, p=0.029	z=1.92, p=0.055	z=1.39, p=0.163
Comparison between retinal and choriocapillaris parameters				
All retinal parameters	0.821 (0.737 to 0.905)	0.834 (0.753 to 0.916)	0.667 (0.498 to 0.836)	0.838 (0.786 to 0.890)
All choriocapillaris parameters§	0.954 (0.909 to 0.999)	0.789 (0.706 to 0.872)	0.733 (0.577 to 0.889)	0.830 (0.759 to 0.901)
AUC comparison*	z=2.77, p=0.006	z=1.07, p=0.286	z=0.849, p=0.396	z=0.334, p=0.738

The multiclass AUC is calculated as the average of all possible pairwise AUCs, ie, no DR-NPDR and NPDR-PDR.

*CIs and Wald-test p values were calculated using SEs from non-parametric cluster bootstrapping with individuals as the unit of sampling and stratified by DR severity.

†Hand and Till.⁶⁷

‡Parameters selected in bold.

§Adjusted for age, gender and systolic blood pressure.

¶The first two principal components of a principal components analysis of the five flow deficit density parameters.

AUC, areas under the receiver-operating characteristic curve; DCP, deep capillary plexus; DM, diabetes mellitus; DR, diabetic retinopathy; FAZ, fovea avascular zone; NPDR, non-proliferative diabetic retinopathy; OCTA, optical coherence tomography angiography; PDR, proliferative diabetic retinopathy; SCP, superficial capillary plexus.

($p=0.41$), age ($p=0.37$), diabetes duration ($p=0.13$), the presence of hypertension ($p=0.33$), serum glucose ($p=0.21$), creatinine ($p=0.54$), cholesterol ($p=0.11$), high-density lipoprotein (HDL) cholesterol ($p=0.52$), low-density lipoprotein cholesterol ($p=0.05$) and triglycerides ($p=0.32$) among groups, but systolic blood pressure was higher in the PDR group than no DR group ($p=0.001$), and cholesterol ratio (total/HDL) was higher PDR group than no DR or NPDR ($p=0.008$).

Examples of OCTA images from retinal plexuses and choriocapillaris of patients with different DM and DR stages are shown in [figure 1](#). A retinal perfusion reduction in superficial capillary plexus (SCP) and deep capillary plexus (DCP) was associated with severer DR. Worsen DR was also associated with rarefaction of the choriocapillaris and increased number and area of large FDs. The quantitative analysis from retinal and choriocapillaris metrics is summarised in [table 2](#). Boxplots of the choriocapillaris and retinal OCTA metrics further highlighted the relationship between OCTA metrics and DR severities in online supplemental figure S2. As expected, worsening DR was associated with most parameters, but no trend was observed in the deep FAZ area ($p=0.619$). Interestingly, there was an initial non-significant increase in the DCP in eyes with DM but no DR.

Moreover, flow deficit density (FDD) increased with DR severities, and setting a size selectivity on FDD could better stratify the DR severities.

Using both Pearson's R and R^2 , full correlation matrices are shown in online supplemental figure S3. Parameters from retinal vasculature, FAZ and choriocapillaris were not well correlated ($R^2=0.18$ (0.10)), and weak correlations were detected between SCP and DCP parameters ($R^2=0.39$ (0.10)), as well as between superficial and deep FAZ parameters ($R^2=0.08$ (0.06)).

Further quantification of the diagnostic power of different OCTA metrics was listed in [table 3](#). Among all the retinal OCTA metrics, VD in SCP in its 500 µm annulus had the highest AUC. Moderate discrimination of FAZ metrics was shown in multiple DR severity comparisons. Superficial FAZ perimeters had higher AUC in multiclass comparison (0.691 (0.618 to 0.764)) and DR versus no DR comparison (0.741 (0.662 to 0.820)), while PDR was best discriminated by the area of deep FAZ (0.701 (0.554 to 0.847)) from NPDR.

The discriminative power of choriocapillaris parameters was higher than that of retinal and FAZ parameters for detecting DM and DR. Stratifying choriocapillaris FDD by size could increase the discrimination between DR severities. This difference was

A. AUCs with combined parameters



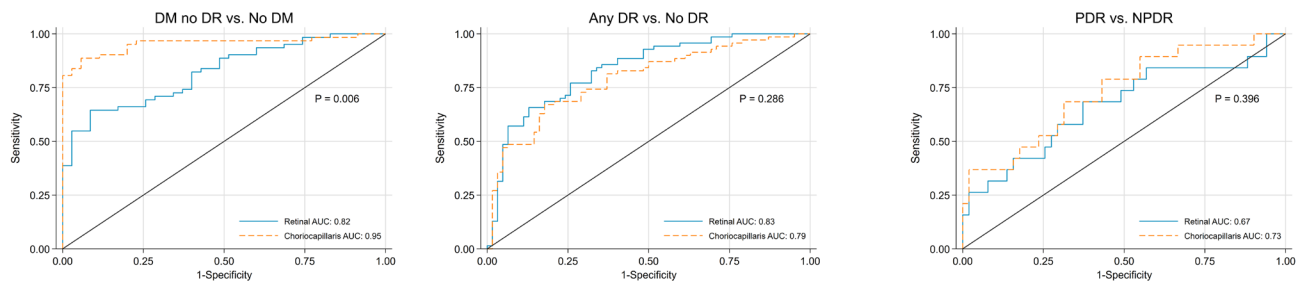

B. AUCs with individual parameters

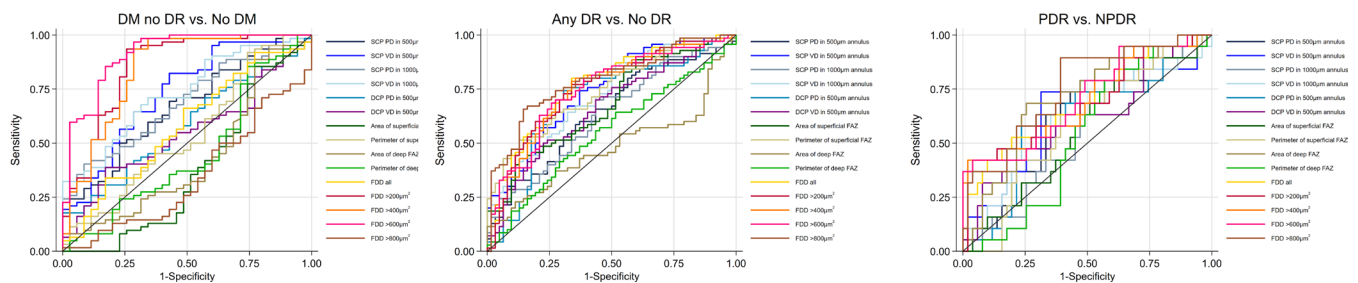

Figure 2 Perfusion density change and discriminative power in stratified DR severities. (A) Total perfusion reduction; (B) capillary reduction; (C) ROC curves for discriminating DR severities using TPD and CPP. AUC, areas under the receiver-operating characteristic curve; DM, diabetes mellitus; DR, diabetic retinopathy; FAZ, fovea avascular zone; FDD, flow deficit density; NPDR, non-proliferative diabetic retinopathy; PDR, proliferative diabetic retinopathy.

significant for group 1 (AUC: 0.579 (0.455 to 0.704) FDD all; 0.912 (0.839 to 0.985) FDD₆₀₀, $p < 0.001$) and multiclass DR detection (AUC: 0.762 (0.697 to 0.826) FDD₆₀₀; 0.855 (0.806 to 0.905) FDD all, $p < 0.001$).

Using a multivariable logistic regression model, AUCs with combined predictors were higher than AUC from any individual predictor. Excellent AUCs were achieved in differentiating groups 1 and 2 and multiclass (AUC > 0.89). Comparison between retinal and choriocapillaris parameters in discriminating different DR groups and the performance of individual parameters are shown in [figure 2](#). Retinal and choriocapillaris parameters yielded similar AUC in groups 2 and 3 and multiclass, but group 1 comparison was more accurate to choriocapillaris parameters ($p < 0.001$). Combining all parameters significantly improved the discrimination in group 2 (0.907 (0.853 to 0.961) vs 0.861 (0.800 to 0.922), $p = 0.029$), as compared with selecting the best predictor from each category.

DISCUSSION

In this study, we evaluated several OCTA metrics known to be affected in type II diabetes in the eyes of persons with and without DR. We examined retinal vascular perfusion density, vessel density, FAZ parameters and choriocapillaris parameters. We also evaluated a multivariable prediction model which combined OCTA parameters from retinal and choroidal microvasculature for DR diagnosis. We found that FDD with a size threshold better stratified DR severity, and our findings suggest that incorporating retinal and choroidal microvascular metrics improves the discriminative power of our models identifying eyes with no DR from those with DR.

Focal and diffuse rarefaction of choriocapillaris has been well documented in patients with diabetes using histology.²² OCTA allows quantification of the FDD in vivo with high reproducibility.^{41 46} It has elucidated some of the earliest changes in the retinal vasculature in DR. Notably, focal rarefaction was more

prominent in the fovea and is generally due to an excessive change in the size of a few FDs.²² Consistent with the previous studies,^{10 11 13 14 17 32} we found that increased FD density was strongly associated with the level of DR, and a significant difference was found between the no DM and DM no DR ($p < 0.01$). The loss of the choriocapillaris or the decrease of the flow signal to the noise floor could result in the merging of the several small FDs into a large FD. This effect would decrease the number of small FD and increase the number of large FD, which could be described as a change of FD size and density relationship.^{36 47} By stratifying FDD by size, and simply calculating the FDD with a size threshold could increase the sensitivity of detecting the rarefaction from both focal and diffuse choriocapillaris degeneration in DR.

Multivariable models perform better than single biomarkers in discriminating most diseases,^{48 49} and in the field of ophthalmology, it has been adopted to predict glaucoma,⁵⁰ myopia⁵¹ and DR.⁵² Recently, Ashraf *et al*⁵³ established a multivariable regression model using retinal OCTA metrics to increase the sensitivity and specificity in differentiating NPDR and PDR as well as no DR and no DM. Our study evaluated whether adding OCTA metrics from choriocapillaris will improve discriminatory performance. The retina receives its blood supply from two independent circulations, the retinal and choroidal circulations with different anatomical structures, flow rates and regulatory mechanisms. The retinal vasculature primarily nourishes the inner retina, while the choroidal vasculature mainly provides oxygen and metabolic supply to the outer retina, including photoreceptors.⁵⁴ Compared with retinal vasculature changes, diabetic choroidopathy is less well characterised and its relationship to DR is less clear. The physiological differences between retinal and choroidal circulatory systems in terms of blood flow rate, oxygen saturation rate, haemodynamic properties, autoregulatory function, response to hypoxia⁵⁵ and vessel permeability,⁵⁶ are factors that may explain the lack of correlation between

retinal and choroidal blood vascular parameters in the eyes of persons without DM and those with DM. Our data indicate that using the information from both circulatory systems allows better characterisation of the changes in blood flow and vascular regulation that occur with worsening DR. It is notable that in our study we achieved a higher AUC for DR than individual parameter, which is we found to be driven by the parameters that were gained from the analysis of the choriocapillaris. We hypothesise that these OCTA metrics derived through analysis of choriocapillaris might be better biomarkers for early DR.

Other investigators have reported inconsistent findings in the context of OCTA markers in patients with no DRs.^{35–37–59} A recent study by Rosen *et al* reported an initial increase of the PD in patients with DM but no DR using an annulus-based analysis,⁵⁸ while other investigators found no such relationship. The use of the annulus-based analysis can distinguish FAZ, which is affected by ocular magnification.^{60–61} Nonetheless, in keeping with Rosen's observation,⁵⁸ the PD increased in the DCP but decreased in the SVP. Data from prior work suggest that capillary damage is exacerbated by blood viscosity, decreasing blood cell deformability, platelet aggregation, and increasing blood vessel wall stiffness, which results in capillary closure and retinal ischaemia.⁶² Discrepancy in the parameters observed in the SCP and DCP may indicate the different rates of capillary damage with diabetes in these distinct layers, as tissue hypoxia levels, oxygen extraction rates and haemoglobin oxygen affinity rate are not the same and thereby increasing susceptibility to damage in the DCP.^{17–63–64}

Our study has several limitations. We have a relatively small sample size, especially in the PDR group. The image FOV is limited to 3×3 mm which is only a small portion of posterior eye. Patients with pan-retinal photocoagulation (PRP) were not excluded from this study. Although the laser coagulation sites were not within the 3×3 mm FOV, PRP may have a secondary effect on the parafoveal vasculature.⁶⁵ Several patient characteristics were not available in the control group. Our cross-sectional study provided no insight into how well the OCTA detected FD correlate with DR progression. The strict image quality control process excluded 30%–40% of the scans, which might introduce bias in quantification as patients with more severe vision loss may have problems with fixation, which in turn might have resulted in excessive motion artefacts and therefore were more likely to be excluded. The quantification of choriocapillaris can be complicated by instrumental parameters, such as laser power, wavelength, optical resolution, A-scan rate, B-scan rate, sampling rate and motion tracker, as well as algorithm parameters for OCTA calculation, layer segmentation, and FD segmentation. However, discussions on the effect of the parameters on the choriocapillaris quantification are beyond the scope of this paper. The reader is referred to some recent publications that discuss this topic in more detail.^{39–40–66} Finally, we currently do not have an external dataset for the algorithm validation, which is deemed as future work.

In summary, evaluating SS-OCTA parameters from retinal and choroidal microvasculature in 3×3 mm FOV improves the discrimination in early-stage DR, where the predominant changes happen in the choriocapillaris, but not in late-stage DR. It might open on differential therapeutic target sites and potential mechanisms depending on the stage of severity.

Correction notice This article has been corrected since it was first published. The open access licence has been updated to CC BY.

Contributors BT, N-AL, RT collected and analysed the data. ATLG and SN performed the statistical analysis. BT drafted the first version. GT and LS undertook

study concept and design. JC, CMGC, UC, TYW, LS and GT supervised the project. All authors contributed significantly to the final version. GT is the guarantor.

Funding This work was funded by grants from the National Medical Research Council (CG/C010A/2017_SER1; OFIRG/0048/2017; OFLCG/001/2017; OFLCG/004c/2018; TA/MOH-000249-00/2018 and MOH-OFIRG20nov-0014), National Research Foundation Singapore (NRF2019-THE002-0006 and NRF-CRP24-2020-0001), A*STAR (A20H4b0141), the Singapore Eye Research Institute & Nanyang Technological University (SERI-NTU Advanced Ocular Engineering (STANCE) Programme), the Duke-NUS Medical School (Duke-NUS-KP(Coll)/2018/0009A) and the SERI-Lee Foundation (LF1019-1) Singapore.

Competing interests GT reported receiving travel support from Carl Zeiss Pte Ltd; receiving personal fees and consultancy fees from Novartis; receiving grants from Bayer AG and Santen Pharmaceutical Company, Ltd; and receiving travel support from Alcon outside the submitted work.

Patient consent for publication Consent obtained directly from patient(s).

Ethics approval This study involves human participants and was approved by SingHealth Centralized Institutional Review Board SGH DN001 and conducted in accordance to Declaration of Helsinki. Participants gave informed consent to participate in the study before taking part.

Provenance and peer review Not commissioned; externally peer reviewed.

Data availability statement Data are available upon reasonable request.

Supplemental material This content has been supplied by the author(s). It has not been vetted by BMJ Publishing Group Limited (BMJ) and may not have been peer-reviewed. Any opinions or recommendations discussed are solely those of the author(s) and are not endorsed by BMJ. BMJ disclaims all liability and responsibility arising from any reliance placed on the content. Where the content includes any translated material, BMJ does not warrant the accuracy and reliability of the translations (including but not limited to local regulations, clinical guidelines, terminology, drug names and drug dosages), and is not responsible for any error and/or omissions arising from translation and adaptation or otherwise.

Open access This is an open access article distributed in accordance with the Creative Commons Attribution 4.0 Unported (CC BY 4.0) license, which permits others to copy, redistribute, remix, transform and build upon this work for any purpose, provided the original work is properly cited, a link to the licence is given, and indication of whether changes were made. See: <https://creativecommons.org/licenses/by/4.0/>.

ORCID iDs

Bingyao Tan <http://orcid.org/0000-0002-6532-9603>
 Jacqueline Chua <http://orcid.org/0000-0002-6474-5293>
 Simon Nusinovic <http://orcid.org/0000-0002-9599-5818>
 Chui Ming Gemmy Cheung <http://orcid.org/0000-0003-3358-3516>
 Tien Yin Wong <http://orcid.org/0000-0002-8448-1264>
 Leopold Schmetterer <http://orcid.org/0000-0002-7189-1707>

REFERENCES

- 1 Flaxman SR, Bourne RRA, Resnikoff S, *et al*. Global causes of blindness and distance vision impairment 1990–2020: a systematic review and meta-analysis. *Lancet Glob Health* 2017;5:e1221–34.
- 2 Cheung N, Mitchell P, Wong TY. Diabetic retinopathy. *Lancet* 2010;376:124–36.
- 3 Patel V, Rassam S, Newsom R, *et al*. Retinal blood flow in diabetic retinopathy. *BMJ* 1992;305:678–83.
- 4 Fong DS, Aiello L, Gardner TW. Retinopathy in diabetes. *Diabetes Care* 2004.
- 5 Ting DSW, Cheung GCM, Wong TY. Diabetic retinopathy: global prevalence, major risk factors, screening practices and public health challenges: a review. *Clin Exp Ophthalmol* 2016;44:260–77.
- 6 JWY Y, Rogers SL, Kawasaki R. Global prevalence and major risk factors of diabetic retinopathy. *Diabetes Care* 2012.
- 7 Treatment E, Retinopathy D. Fluorescein angiographic risk factors for progression of diabetic retinopathy: ETDRS report number 13. *Ophthalmology* 1991;98:834–40.
- 8 Wilkinson CP, Ferris FL, Klein RE, *et al*. Proposed International clinical diabetic retinopathy and diabetic macular edema disease severity scales. *Ophthalmology* 2003;110:1677–82.
- 9 Sun JK, Aiello LP, Abràmoff MD, *et al*. Updating the staging system for diabetic retinal disease. *Ophthalmology* 2021;128:490–3.
- 10 Thompson IA, Durrani AK, Patel S. Optical coherence tomography angiography characteristics in diabetic patients without clinical diabetic retinopathy. *Eye* 2019;33:648–52.
- 11 Carnevali A, Sacconi R, Corbelli E, *et al*. Optical coherence tomography angiography analysis of retinal vascular plexuses and choriocapillaris in patients with type 1 diabetes without diabetic retinopathy. *Acta Diabetol* 2017;54:695–702.
- 12 Mastropasqua R, D'Aloisio R, Di Antonio L, *et al*. Widefield optical coherence tomography angiography in diabetic retinopathy. *Acta Diabetol* 2019;56:1293–303.

- 13 Cao D, Yang D, Huang Z, *et al.* Optical coherence tomography angiography discerns preclinical diabetic retinopathy in eyes of patients with type 2 diabetes without clinical diabetic retinopathy. *Acta Diabetol* 2018;55:469–77.
- 14 Yang J, Wang E, Zhao X, *et al.* Optical coherence tomography angiography analysis of the choriocapillary layer in treatment-naïve diabetic eyes. *Graefes Arch Clin Exp Ophthalmol* 2019;257:1393–9.
- 15 Lupidi M, Cerquaiglia A, Gujar R, *et al.* Functional correlation between choroidal and retinal vascularity in low-grade diabetic retinopathy. *Acta Diabetol* 2020;57:983–90.
- 16 Dai Y, Zhou H, Chu Z, *et al.* Microvascular changes in the choriocapillaris of diabetic patients without retinopathy investigated by swept-source OCT angiography. *Invest Ophthalmol Vis Sci* 2020;61:50.
- 17 Nesper PL, Roberts PK, Onishi AC, *et al.* Quantifying microvascular abnormalities with increasing severity of diabetic retinopathy using optical coherence tomography angiography. *Invest Ophthalmol Vis Sci* 2017;58:BI0307–15.
- 18 Tan B, Chua J, Lin E, *et al.* Quantitative microvascular analysis with wide-field optical coherence tomography angiography in eyes with diabetic retinopathy. *JAMA Netw Open* 2020;3:e1919469.
- 19 Vujosevic S, Toma C, Villani E, *et al.* Early detection of microvascular changes in patients with diabetes mellitus without and with diabetic retinopathy: comparison between different Swept-Source OCT-A instruments. *J Diabetes Res* 2019;2019:1–12.
- 20 Ting DSW, Tan GSW, Agrawal R, *et al.* Optical coherence tomographic angiography in type 2 diabetes and diabetic retinopathy. *JAMA Ophthalmol* 2017;135:306–12.
- 21 Tsai ASH, Gan ATL, Ting DSW, *et al.* Diabetic macular ischemia: correlation of retinal vasculature changes by optical coherence tomography angiography and functional deficit. *Retina* 2020;40:2184–90.
- 22 Cao J, McLeod S, Merges CA, *et al.* Choriocapillaris degeneration and related pathologic changes in human diabetic eyes. *Arch Ophthalmol* 1998;116:589–97.
- 23 Adhi M, Brewer E, Waheed NK, *et al.* Analysis of morphological features and vascular layers of choroid in diabetic retinopathy using spectral-domain optical coherence tomography. *JAMA Ophthalmol* 2013;131:1267–74.
- 24 Borrelli E, Sarraf D, Freund KB, *et al.* OCT angiography and evaluation of the choroid and choroidal vascular disorders. *Investig Ophthalmol Vis Sci* 2018;58:1–7.
- 25 Regatieri CV, Branchini L, Carmody J, *et al.* Choroidal thickness in patients with diabetic retinopathy analyzed by spectral-domain optical coherence tomography. *Retina* 2012;32:563–8.
- 26 Borrelli E, Sarraf D, Freund KB, *et al.* Oct angiography and evaluation of the choroid and choroidal vascular disorders. *Prog Retin Eye Res* 2018;67:30–55.
- 27 Spaide RF, Fujimoto JG, Waheed NK, *et al.* Optical coherence tomography angiography. *Prog Retin Eye Res* 2018;64:1–55.
- 28 Tan B, Chua J, Barathi VA, *et al.* Quantitative analysis of choriocapillaris in non-human primates using swept-source optical coherence tomography angiography (SS-OCTA). *Biomed Opt Express* 2019;10:356.
- 29 Chu Z, Gregori G, Rosenfeld PJ, *et al.* Quantification of Choriocapillaris with optical coherence tomography angiography: a comparison study. *Am J Ophthalmol* 2019;208:111–23.
- 30 Choi W, Moulton EM, Waheed NK, *et al.* Ultrahigh-speed, swept-source optical coherence tomography angiography in nonexudative age-related macular degeneration with geographic atrophy. *Ophthalmology* 2015;122:2532–44.
- 31 Migacz JV, Gorczynska I, Azimipour M, *et al.* Megahertz-rate optical coherence tomography angiography improves the contrast of the choriocapillaris and choroid in human retinal imaging. *Biomed Opt Express* 2019;10:50.
- 32 Conti FF, Qin VL, Rodrigues EB, *et al.* Choriocapillaris and retinal vascular plexus density of diabetic eyes using split-spectrum amplitude decorrelation spectral-domain optical coherence tomography angiography. *Br J Ophthalmol* 2019;103:452–6.
- 33 Gendelman I, Alibhai AY, Moulton EM, *et al.* Topographic analysis of macular choriocapillaris flow deficits in diabetic retinopathy using swept-source optical coherence tomography angiography. *Int J Retina Vitreous* 2020;6:1–8.
- 34 Conti FF, Song W, Rodrigues EB, *et al.* Changes in retinal and choriocapillaris density in diabetic patients receiving anti-vascular endothelial growth factor treatment using optical coherence tomography angiography. *Int J Retina Vitreous* 2019;5:4–11.
- 35 Dimitrova G, Chihara E, Takahashi H, *et al.* Quantitative retinal optical coherence tomography angiography in patients with diabetes without diabetic retinopathy. *Invest. Ophthalmol. Vis. Sci.* 2017;58:190–6.
- 36 Spaide RF. Choriocapillaris flow features follow a power law distribution: implications for characterization and mechanisms of disease progression. *Am J Ophthalmol* 2016;170:58–67.
- 37 Zhi Z, Qin W, Wang J, *et al.* 4D optical coherence tomography-based micro-angiography achieved by 1.6-MHz FDML swept source. *Opt Lett* 2015;40:1779.
- 38 Tan B, Sim R, Chua J, *et al.* Approaches to quantify optical coherence tomography angiography metrics. *Ann Transl Med* 2020;8:1205.
- 39 Tan B, Chua J, Barathi VA, *et al.* Quantitative analysis of choriocapillaris in non-human primates using swept-source optical coherence tomography angiography (SS-OCTA). *Biomed Opt Express* 2019;10:356–71.
- 40 Zhang Q, Zheng F, Motulsky EH, *et al.* A novel strategy for quantifying choriocapillaris flow voids using swept-source OCT angiography. *Invest Ophthalmol Vis Sci* 2018;59:203–11.
- 41 Lin E, Ke M, Tan B, *et al.* Are choriocapillaris flow void features robust to diurnal variations? A swept-source optical coherence tomography angiography (OCTA) study. *Sci Rep* 2020;10:11249.
- 42 Kurokawa K, Liu Z, Miller DT. Adaptive optics optical coherence tomography angiography for morphometric analysis of choriocapillaris [Invited]. *Biomed Opt Express* 2017;8:1803.
- 43 McLeod DS, Luttly GA. High-Resolution histologic analysis of the human choroidal vasculature. *Invest Ophthalmol Vis Sci* 1994;35:3799–811.
- 44 Obuchowski NA. Nonparametric analysis of clustered ROC curve data. *Biometrics* 1997;53:567–78.
- 45 Davison AC, Hinkley DV. *Bootstrap methods and their application*. Cambridge university press, 1997.
- 46 Tan B, Chua J, Barathi VA, *et al.* Quantitative analysis of choriocapillaris in non-human primates using swept-source optical coherence tomography angiography (SS-OCTA). *Biomed Opt Express* 2019;10:356–71.
- 47 Spaide RF. CHORIOCAPILLARIS signal voids in maternally inherited diabetes and deafness and in pseudoxanthoma elasticum. *Retina* 2017;37:2008–14.
- 48 Zou KH, O'Malley AJ, Mauri L. Receiver-operating characteristic analysis for evaluating diagnostic tests and predictive models. *Circulation* 2007;115:654–7.
- 49 Park SH, Goo JM, Jo C-H, . Receiver operating characteristic (ROC) curve: practical review for radiologists. *Korean J Radiol* 2004;5:11.
- 50 Ocular Hypertension Treatment Study Group, European Glaucoma Prevention Study Group, Gordon MO, *et al.* Validated prediction model for the development of primary open-angle glaucoma in individuals with ocular hypertension. *Ophthalmology* 2007;114:10–9.
- 51 Tong L, Wong EH, Chan YH, *et al.* A multiple regression approach to study optical components of myopia in Singapore school children. *Ophthalmic Physiol Opt* 2002;22:32–7.
- 52 Harris Nwanyanwu K, Talwar N, Gardner TW, *et al.* Predicting development of proliferative diabetic retinopathy. *Diabetes Care* 2013;36:1562–8.
- 53 Ashraf M, Nesper PL, Jampol LM, *et al.* Statistical model of optical coherence tomography angiography parameters that correlate with severity of diabetic retinopathy. *Invest Ophthalmol Vis Sci* 2018;59:4292–8.
- 54 Schmetterer L, Kiel JW. *Ocular Blood Flow*. Springer Science & Business Media, 2012.
- 55 Geiser MH, Riva CE, Dorner GT, *et al.* Response of choroidal blood flow in the foveal region to hyperoxia and hyperoxia-hypercapnia. *Curr Eye Res* 2000;21:669–76.
- 56 Stitt AW, Curtis TM, Chen M, *et al.* The progress in understanding and treatment of diabetic retinopathy. *Prog Retin Eye Res* 2016;51:156–86.
- 57 Simonett JM, Scarinci F, Picconi F, *et al.* Early microvascular retinal changes in optical coherence tomography angiography in patients with type 1 diabetes mellitus. *Acta Ophthalmol* 2017;95:e751–5.
- 58 Rosen RB, Andrade Romo JS, Krawitz BD, *et al.* Earliest evidence of preclinical diabetic retinopathy revealed using optical coherence tomography angiography perfused capillary density. *Am J Ophthalmol* 2019;203:103–15.
- 59 Al-Sheikh M, Akil H, Pfau M, *et al.* Swept-source OCT angiography imaging of the foveal avascular zone and macular capillary network density in diabetic retinopathy. *Invest Ophthalmol Vis Sci* 2016;57:3907.
- 60 Sampson DM, Gong P, An D, *et al.* Axial length variation impacts on superficial retinal vessel density and foveal avascular zone area measurements using optical coherence tomography angiography. *Invest Ophthalmol Vis Sci* 2017;58:3065.
- 61 Llanas S, Linderman RE, Chen FK, *et al.* Assessing the use of incorrectly scaled optical coherence tomography angiography images in peer-reviewed studies: a systematic review. *JAMA Ophthalmol* 2020;138:86.
- 62 McMillan DE. The effect of diabetes on blood flow properties. *Diabetes* 1983;32 Suppl 2:56–63.
- 63 Standl E, Kolb HJ. 2,3-Diphosphoglycerate fluctuations in erythrocytes reflecting pronounced blood glucose variation. in-vivo and in-vitro studies in normal, diabetic and hypoglycaemic subjects. *Diabetologia* 1973;9:461–6.
- 64 Duh EJ, Sun JK, Stitt AW. Diabetic retinopathy: current understanding, mechanisms, and treatment strategies. *JCI Insight* 2017;2. doi:10.1172/jci.insight.93751. [Epub ahead of print: 20 Jul 2017].
- 65 Cole ED, Novais EA, Louzada RN, *et al.* Visualization of changes in the choriocapillaris, choroidal vessels, and retinal morphology after focal laser photocoagulation using OCT angiography. *Invest Ophthalmol Vis Sci* 2016;57:OCT356.
- 66 Byon I, Nassisi M, Borrelli E, *et al.* Impact of slab selection on quantification of Choriocapillaris flow deficits by optical coherence tomography angiography. *Am J Ophthalmol* 2019;208:397–405.
- 67 Hand DJ, Till RJ. A simple Generalisation of the area under the ROC curve for multiple class classification problems. *Mach Learn* 2001;45:171–86.