

PostScript

LETTERS

Macular degeneration associated with a novel Treacher Collins *tcof1* mutation and evaluation of this mutation in age related macular degeneration

Treacher Collins syndrome (TCS) results from defects in a nucleolar trafficking protein (Treacle) coded for by the *TCOF1* gene.¹ The purpose of this report is, firstly, to describe an isolated male with TCS associated with macular degeneration who also had a novel *TCOF1* gene mutation and, secondly, to evaluate this mutation in a well characterised cohort of 95 patients with age related macular degeneration (AMD).

Case report

A 44 year old man presented with a 1 month history of metamorphopsia. He had minimal dysmorphic features but was noted to have an antimongoloid slant of the palpebral fissures with mild flattening of the midface. Sensorineural deafness had been diagnosed from childhood but the external ears were normal in appearance. Best corrected visual acuity was 6/9 (-2.25 DS) right eye and 6/24 (-1.50 DS) left eye. Ocular examination revealed bilateral posterior embryotoxon with

adhesions between iris and Schwalbe's line, and iris hypoplasia. No eyelid colobomata were present. Posterior segment examination (fig 1) revealed atrophic macular degeneration in both eyes and a choroidal neovascular membrane (CNV) in the left eye confirmed on fluorescein angiography. No drusen were seen in either eye. Mutation screening of *TCOF1* gene was instigated because his facial appearance and deafness suggested possible TCS. A mutation was identified in exon 13 (2055 del AG), which is predicted to create a premature stop codon. In view of this unique genotype and phenotype we wished to evaluate whether this mutation in the *TCOF1* gene was commonly associated with macular degeneration. Ninety five white patients with AMD were therefore screened for the 2055 del AG mutation by denaturing high performance liquid chromatography (dHPLC),² using the DNA from our patient with TCS as a positive control (fig 2). The spectrum of AMD in this cohort was AREDS grade I (21 patients); AREDS grade II (20 patients); AREDS grade III (19 patients) and AREDS grade IV (35 patients).³ No abnormal chromatograms were detected in any of these patients.

Comment

Ophthalmological features in TCS may be extensive, but rarely involve intraocular structures. Common features include astigmatism, defective inferior lateral angle of the orbit, caudal displacement of the

superolateral orbit, coloboma of the lateral part of the lower lid, pseudocoloboma of the eyelids, lateral canthal dystopia, nasolacrimal obstruction, orbital and limbal dermoids, and microphthalmos.⁴ Hansen *et al*⁵ have observed bilateral iris, choroid, and optic nerve colobomata. Cataracts, lacrimal duct atresia, pupillary ectopia, distichiasis, and uveal colobomas have been reported less frequently. A solitary case with aniridia, sclerocornea, and retinal maldevelopment has also been reported.⁶ We believe this is the first report of atrophic macular degeneration and CNV demonstrated in a patient with a proved molecular diagnosis of TCS.

Disease expressivity is highly variable in TCS, ranging from the clinically undetectable to death in the perinatal period.⁶ The late clinical presentation in our case may be explained by the mild phenotype in the spectrum of TCS. The TCS Collaborative Group⁷ first identified different mutations in the *TCOF1* gene in each of five unrelated families with TCS. All of the mutations were predicted to result in a premature stop codon leading to premature termination of the protein product. Since then over 100 disease causing mutations have been reported⁸ throughout the *TCOF1* gene in patients with TCS, which represented a detection rate of 60%. Our patient has a 2055 del AG mutation in exon 13 of the *TCOF1* gene which has not been previously reported. We speculated that there may be a causal relation between the mutation and the macular degeneration seen in our patient with TCS.

The specific role of *TCOF1* in the molecular pathogenesis of TCS remains elusive, but mechanisms such as abnormal neural crest cell migration and abnormal cell death seem important.⁹ *TCOF1* is expressed in the human eye and apoptotic regression has been described in organs such as ears and kidneys in animal models of TCS.¹⁰ Therefore, it seemed possible that this *TCOF1* mutation may also trigger cellular apoptosis resulting in atrophic macular degeneration. However, we tested for the presence of this mutation in 95 patients with AMD but did not identify any mutation carriers in this cohort.

We acknowledge that it is possible that this macular finding is incidental to TCS and the *TCOF1* mutation. The early age of onset of macular degeneration in this patient is also atypical for AMD. We also note that the macular degeneration seen in this patient is more severe than would be expected with his low degree of myopia. It is therefore possible that patients with TCS may have an increased risk of developing macular degeneration.

In summary, we describe a new clinical phenotype in a patient with molecularly proved TCS and a novel *TCOF1* mutation. Although most cases of TCS present early in life, ophthalmologists need to review adults with TCS to see if macular degeneration is more widespread than reported. This mutation, however, does not appear to be implicated in AMD.

S V Goverdhan, I K Temple, J Self, A J Lorty
Human Genetics Division, University of Southampton, UK

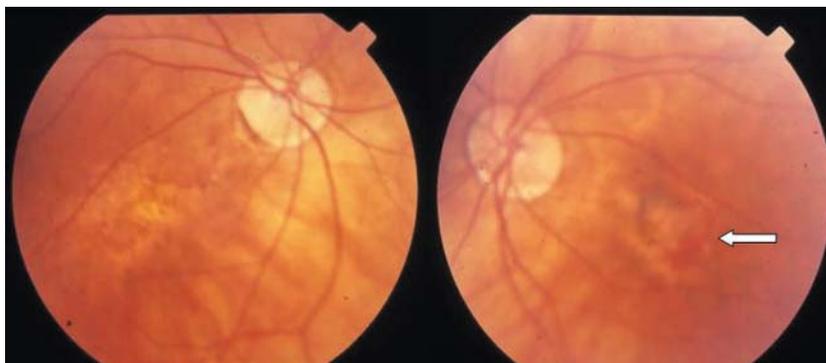

Figure 1 Both eyes showing atrophic macular degeneration. The left eye in addition has subretinal haemorrhage (white arrow) with choroidal neovascularisation.

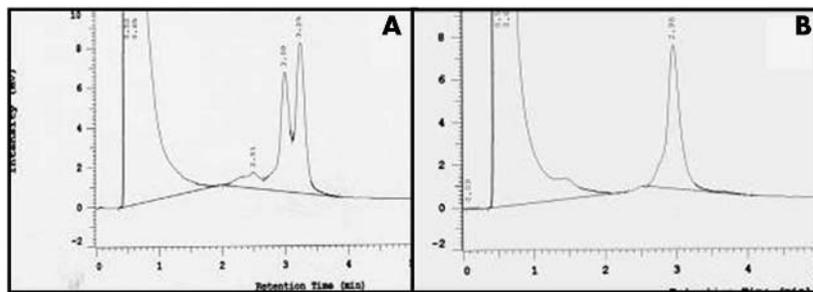

Figure 2 Mutation screening chromatograms. (A) A double peak is seen indicating the base pair mismatch in the proband. (B) A normal wave tracing from a screened AMD sample.

S V Goverdhan, J Self, A J Lotery
Southampton Eye Unit, Southampton University
Hospitals, Southampton, UK

M J Dixon
School of Biological Sciences, University of
Manchester, UK

A R Evans
Eye Unit, Queen Alexandra Hospital, Portsmouth, UK

Correspondence to: Professor Andrew Lotery, The
University of Southampton, Southampton Eye Unit,
Mailpoint 104, Southampton General Hospital,
Tremona Road, Southampton SO16 6YD, UK;
a.j.lotery@soton.ac.uk

doi: 10.1136/bjo.2004.064139

Accepted for publication 9 January 2005

References

- 1 **Dixon MJ**, Read AP, Donnai D, *et al.* The gene for Treacher Collins syndrome maps to the long arm of chromosome 5. *Am J Hum Genet* 1991;**49**:17–22.
- 2 **Underhill PA**, Jin L, Lin AA, *et al.* Detection of numerous Y chromosome biallelic polymorphisms by denaturing high-performance liquid chromatography. *Genome Res* 1997;**7**:996–1005.
- 3 **Age-Related Eye Disease Study Research Group.** Risk factors associated with age-related macular degeneration. A case-control study in the age-related eye disease study: age-related eye disease study report number 3. *Ophthalmology* 2000;**107**:2224–32.
- 4 **Marsh KL**, Dixon MJ. Treacher Collins syndrome. *Adv Otorhinolaryngol* 2000;**56**:53–9.
- 5 **Hansen M**, Lucarelli MJ, Whiteman DA, *et al.* Treacher Collins syndrome: phenotypic variability in a family including an infant with arhinia and uveal colobomas. *Am J Med Genet* 1996;**61**:71–4.
- 6 **Prenner JL**, Binenbaum G, Carpentieri DF, *et al.* Treacher Collins syndrome with novel ophthalmic findings and visceral anomalies. *Br J Ophthalmol* 2002;**86**:472–3.
- 7 **The Treacher Collins Syndrome Collaborative Group.** Positional cloning of a gene involved in the pathogenesis of Treacher Collins syndrome. *Nat Genet* 1996;**12**:130–6.
- 8 **Splendore A**, Silva EO, Alonso LG, *et al.* High mutation detection rate in TCOF1 among Treacher Collins syndrome patients reveals clustering of mutations and 16 novel pathogenic changes. *Hum Mutat* 2000;**16**:315–22.
- 9 **Dixon J**, Brakebusch C, Fassler R, *et al.* Increased levels of apoptosis in the prefusion neural folds underlie the craniofacial disorder, Treacher Collins syndrome. *Hum Mol Genet* 2000;**9**:1473–80.
- 10 **Xu PX**, Adams J, Peters H, *et al.* Eya1-deficient mice lack ears and kidneys and show abnormal apoptosis of organ primordia. *Nat Genet* 1999;**23**:113–17.

Bilateral ischaemic retinal vasculopathy in scleroderma

Patients with scleroderma experience ophthalmic symptoms related to dry eyes. Involvement of the posterior segment is often subclinical and visual loss as a direct result of the disease is rare. We report for the first time a patient with a bilateral ischaemic retinopathy with neovascularisation that responded to panretinal scatter photocoagulation.

Case report

A 51 year old woman with known scleroderma presented with a 9 month history of increasing visual loss. She had presented at the age of 49 with a 4 year history of typical Raynaud's phenomenon and a 6 month

history of symmetrical skin induration affecting her hands, feet, and face.

Subsequently skin sclerosis extended over the chest wall and proximal limbs, typical of diffuse systemic sclerosis. She also had oesophageal involvement and interstitial lung fibrosis. Initially she responded well to symptomatic treatment, but 2 years later she developed worsening breathlessness and pulmonary hypertension was confirmed by right heart catheter.

At the time of presentation to the eye clinic her blood pressure was well controlled and her blood sugars were normal. On examination, best corrected visual acuity was 6/9+2, N6 in the right eye and 6/12+2, N8 left eye. Anterior segment examination and intraocular pressures were normal.

Dilated fundal examination showed bilateral disc neovascularisation, multiple cotton wool spots, and marked venous tortuosity (fig 1). Fluorescein angiography showed marked bilateral capillary closure, disc neovascularisation, and left macular ischaemia (fig 2).

A left panretinal photocoagulation was performed the same day and the right treated similarly 2 weeks later. Two weeks later, there was no objective change in her acuities but fundal examination showed partial regression of the disc new vessels.

She subsequently deteriorated systemically and died of cardiac failure secondary to pulmonary hypertension 30 months after her initial presentation.

Comment

Scleroderma targets many organs, including the skin, blood vessels, synovium,

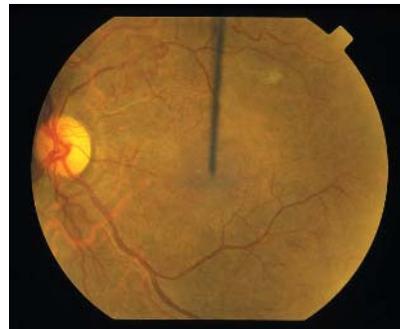

Figure 1 Colour fundus photograph of the left eye, showing disc neovascularisation, cotton wool spots and marked venous tortuosity.

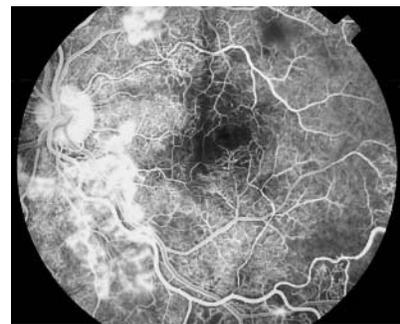

Figure 2 Fluorescein angiogram of the left eye, showing disc neovascularisation, macular ischaemia, and marked capillary closure.

gastrointestinal tract, kidneys, heart, and lungs. The lesions of scleroderma are typified by inflammation and microvasculopathy, which in turn stimulate collagen overproduction and fibrosis.

Keratoconjunctivitis sicca is the most common ocular complication of scleroderma, present in up to 70% of cases,¹ and may be complicated by foreshortening of the conjunctival fornices.² Choroidal disease is also common in scleroderma; one series reported that 53% of cases had patchy areas of non-perfusion on fluorescein angiography (FFA), undetectable in all but one, on funduscopy.³ Another study found choriocapillaris abnormalities and normal fundi in seven of 21 FFAs.⁴

Retinopathy in scleroderma has been described in two patients. The first of these was thought to be related to uncontrolled systemic hypertension, with funduscopic findings of cotton wool spots, oedema, and haemorrhages. The second case, with normal blood pressure and normal fundi, was found to have histopathological changes throughout the retina consisting of extensive vacuolation in the nerve fibre, ganglion cell, and plexiform layers.⁵

Horan reported the ophthalmological findings in a series of 23 patients; only one patient was found to have a small superficial retinal haemorrhage, in the absence of vascular risk factors.⁶

Hypertensive retinopathy and branch vein and artery occlusions have been described and it has been noted by several authors that the retinopathy is more florid than would be expected with the level of recorded blood pressure. Our patient developed pulmonary hypertension secondary to a fibroproliferative pulmonary vasculopathy. It is well recognised that other vascular beds (renal, digital, and gut) also have intimal proliferation and fibrosis in scleroderma, and it is likely that this was the pathological process underlying the patient's eye disease.

To our knowledge, this is the first report of frank bilateral ischaemic retinopathy in association with scleroderma and the first to document neovascularisation at the disc with a beneficial response to laser photocoagulation.

M Minasian, M Stanford, E Graham

Medical Eye Unit, St Thomas's Hospital, London, UK

C P Denton, C Black

Scleroderma Unit, Royal Free Hospital, London, UK

Correspondence to: Meg Minasian, Medical Eye Unit, St Thomas's Hospital, London, UK; megminasian@hotmail.com

doi: 10.1136/bjo.2004.064199

Accepted for publication 25 January 2005

References

- 1 **Frohman L.** Systemic disease and neuro-ophthalmology: annual update 2000 (Part II). *J Neuro-Ophthalmol* 2001;**21**:74–82.
- 2 **Foster CS.** Systemic lupus erythematosus, discoid lupus erythematosus, and progressive systemic sclerosis. *Int Ophthalmol Clin* 1997;**37**:93–110.
- 3 **Grennan DM**, Forrester J. Involvement of the eye in SLE and scleroderma. A study using fluorescein angiography in addition to clinical ophthalmic assessment. *Ann Rheum Dis* 1977;**36**:152–6.
- 4 **Serup L**, Serup J, Hagdrup H. Fundus fluorescein angiography in generalised scleroderma. *Ophthalmic Res* 1987;**19**:303–8.

- 5 Maclean H, Guthrie W. Retinopathy in Scleroderma. *Trans Ophthalmol Soc UK* 1970;89:209-20.
- 6 Horan EC. Ophthalmic manifestations of progressive systemic sclerosis. *Br J Ophthalmol* 1969;53:388-92.

An Arg311Gln NR2E3 mutation in a family with classic Goldmann-Favre syndrome

Goldmann-Favre syndrome (GFS) is one of the rarest inherited vitreoretinal dystrophies that manifests with hemeralopia, degenerative vitreous changes, peripheral and central retinoschisis, a liquefied vitreous cavity with preretinal band-shaped structures, macular oedema, cataract formation, and an abnormal electroretinogram (ERG).¹⁻³ The term “clumped pigmentary retinal degeneration” (CPRD) describes a group of patients with decreased night and peripheral vision who have round and irregular clumps of pigment in the mid-peripheral fundus with little or no evidence of bone spicule formation.⁴ This pattern of pigmentation occurs in retinitis pigmentosa (RP) with preserved para-arteriolar retinal pigment epithelium (PPRPE),⁵ enhanced S-cone syndrome (ESCS), and GFS, and these disorders share common mutations in the NR2E3 gene, which is involved in retinal cell fate determination.⁶

We present clinical and molecular genetic studies of a family from the United Arab Emirates with a classic GFS phenotype and a mutation in the NR2E3 gene.

Case reports

Two affected siblings and two unaffected siblings from a consanguineous family in which there were nine unaffected siblings were examined. GFS was diagnosed according to previous clinical descriptions of the disease.^{1,2} Complete ocular examinations, fluorescein angiography (FA), ERG, and

optical coherence tomography (OCT) were done. ERGs were performed according to ISCEV recommendations.⁷

Blood samples were obtained to study the NR2E3 gene after informed consent was secured following explanation of the procedures; all studies conformed to the standards of the institutional review board at the Cleveland Clinic Foundation and the Declaration of Helsinki.

DNA was extracted from leucocytes and the coding exons of the NR2E3 gene were amplified using polymerase chain reaction (PCR) with published primers and methodology.^{4,8} Sequencing was accomplished using an automated sequencing unit (Beckman-Coulter, CEQ 2000).

Case 1 had a best corrected visual acuity of 20/200 right eye with +0.25+0.50×135 and 20/400 left eye with +1.00 sphere, and case 2 had a best corrected visual acuity 20/60 right eye with -3.75+2.25×080 and 20/50 left eye with -2.75+2.75×085. External ocular examination, pupillary reaction, applanation tonometry, and slit lamp biomicroscopy were within normal limits. Both patients had macular schisis and yellowish lesions, some with pigmented edges, deep to the neurosensory retina in both eyes (fig 1A and 1B). Both patients had prominent macular oedema in both eyes detected on FA and OCT (fig 1C and 1D). ERGs obtained to low intensity stimuli presented to the dark adapted eye were not different from the baseline. When a high intensity stimulus flash was used, large amplitude ERGs were obtained (fig 2). These responses had an abnormally slow waveform. Unlike control subjects, the presence of a steady adapting field had a modest effect on ERG amplitude and almost no effect on ERG waveform in the two patients. Flicker ERGs were also slower than control.

Both patients were homozygous for a point mutation 932 G>A in exon 6, leading to an

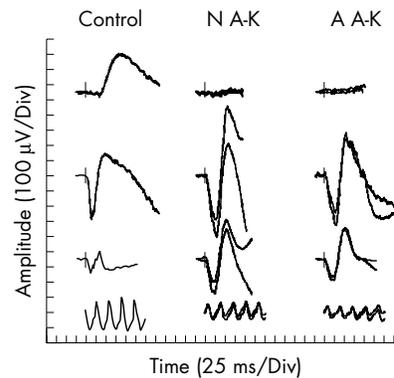

Figure 2 ERGs recorded from a normal control subject (left) and from patients N A-K (case 1, middle) and A A-K (case 2, right). Different rows indicate different stimulus conditions: top row, dark adapted ERG recorded to -2.0 log cd s/m² stimulus; second row, dark adapted ERG recorded to 0.5 log cd s/m² stimulus; third row, light adapted ERG recorded to 0.5 log cd s/m² stimulus; fourth row, 31 Hz flicker ERG recorded to 0.5 log cd s/m² stimulus. Vertical bars indicate time of flash presentation. For both patients, the responses obtained from the two eyes are superimposed.

Arg311Gln change in the NR2E3 protein (fig 3). One of the unaffected siblings carried one mutant allele and the other was not a carrier.

Comment

NR2E3 encodes a retinal nuclear receptor and is part of a large family of nuclear receptor transcription factors involved in signaling pathways for photoreceptors.⁹ This retinal nuclear receptor, limited to the outer nuclear layer of the human retina, has been shown to regulate pathways involved in embryonic

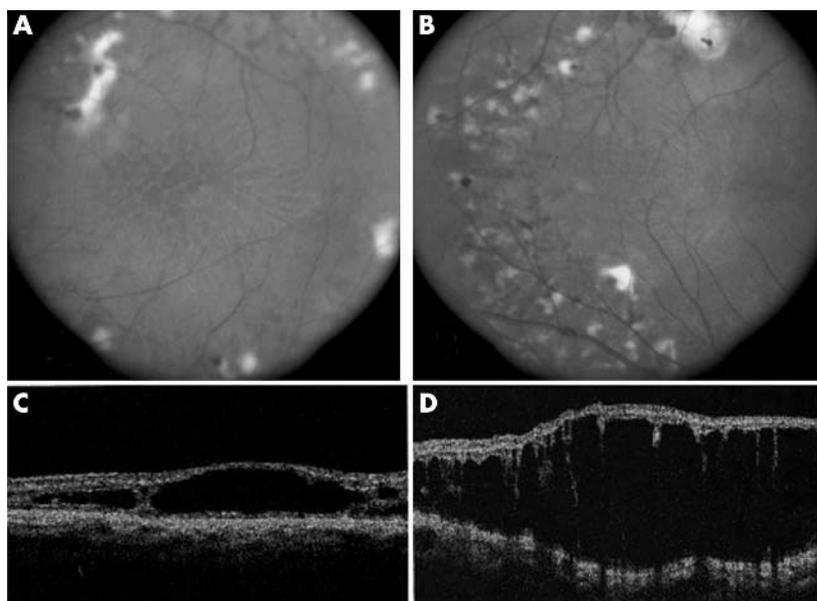

Figure 1 (A) Posterior pole photograph of case 1’s right eye reveals macular retinoschisis, subretinal whitish band-like lesions, and round clumps of pigment. (B) Fundus photograph of case 1’s right eye demonstrates yellow lesions deep to the retina with nummular areas of clumped pigment. (C) OCT image of case 1’s right eye shows multiple, large cystic spaces in the neurosensory retina of the macula. (D) OCT image of case 1’s left eye shows multiple macular schisis cavities in the neurosensory retina.

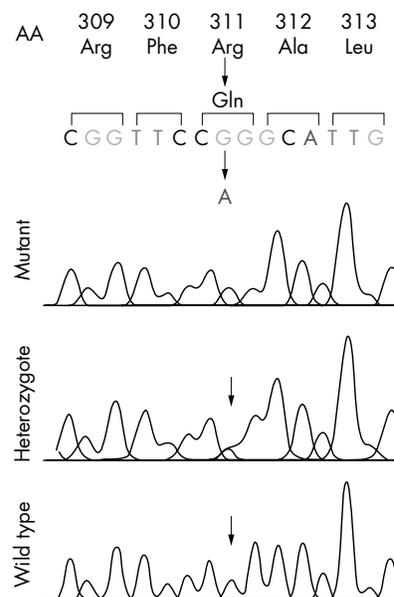

Figure 3 G→A mutation changes amino acid 311 from Arg to Gln. Sequences are shown from homozygous patient (top), heterozygous carrier (middle), and normal control (bottom).

development,^{8,10} as well as maintain proper cell function in adults.⁹ The homozygous mutation, Arg311Gln, in exon 6 of the *NR2E3* gene causes ESCS, CPRD, and RP by previous reports.^{4,8,11} Sharon *et al* reviewed the literature and found that exon 6 is where most disease mutations are found. The mechanism for the phenotypic variability associated with the Arg311Gln mutation is unclear but *NR2E3* appears to have a role in determining photoreceptor phenotype.⁶

Mutations in *NR2E3* result in retinal disorganisation¹² as a result of defective development, known as S-cone fragility, or abnormal maintenance of mature photoreceptors.^{8,10,13} This abnormal retinal architecture is evidenced phenotypically as macular retinoschisis, as in GFS. From a clinical perspective, OCT testing in our patients has provided information about the location of retinoschisis typically found in the neurosensory retina in GFS and supports one previous report.¹⁴ Our study corroborates previous reports that the classic GFS phenotype results from mutations in the *NR2E3* gene, and that the combination of night blindness and clumped retinal pigment deposits should raise suspicion that a patient may have a mutation in the *NR2E3* gene.

Acknowledgements

Supported by NEI Core Grant R24 EY15638. We thank Neal Peachey for comment on the manuscript and assistance in preparing the ERG figure.

S H Chavala*, A Sari*, H Lewis, G J T Pauer, E Simpson, S A Hagstrom, E I Traboulsi
Cole Eye Institute, Cleveland Clinic Foundation, Cleveland, OH 44195, USA

Correspondence to: Elias I Traboulsi, MD, Cole Eye Institute, The Cleveland Clinic Foundation, Desk i-32, 9500 Euclid Avenue, Cleveland, OH 44195, USA; traboue@ccf.org

doi: 10.1136/bjo.2005.068130

Accepted for publication 5 February 2005

*These two authors contributed equally to the study.

The authors have no relevant financial interest in this article.

References

- Favre M. Two cases of hyaloid-retinal degeneration. *Ophthalmologica* 1958;135:604-9.
- MacVicar JE, Wilbrandt HR. Hereditary retinoschisis and early hemeralopia. A report of two cases. *Arch Ophthalmol* 1970;83:629-36.
- Fishman GA, Jampol LM, Goldberg MF. Diagnostic features of the Favre-Goldmann syndrome. *Br J Ophthalmol* 1976;60:345-53.
- Sharon D, Sandberg MA, Caruso RC, *et al*. Shared mutations in *NR2E3* in enhanced S-cone syndrome, Goldmann-Favre syndrome, and many cases of clumped pigmentary retinal degeneration. *Arch Ophthalmol* 2003;121:1316-23.
- Heckenlively JR. Preserved para-arteriole retinal pigment epithelium (PPRPE) in retinitis pigmentosa. *Br J Ophthalmol* 1982;66:26-30.
- Haider NB, Naggert JK, Nishina PM. Excess cone cell proliferation due to lack of a functional *NR2E3* causes retinal dysplasia and degeneration in rd7/rd7 mice. *Hum Mol Genet* 2001;10:1619-26.
- Marmor MF, Holder GE, Seeliger MW, *et al*. Standard for clinical electroretinography (2004 update). *Doc Ophthalmol* 2004;108:107-14.
- Haider NB, Jacobson SG, Cideciyan AV, *et al*. Mutation of a nuclear receptor gene, *NR2E3*, causes enhanced S cone syndrome, a disorder of retinal cell fate. *Nat Genet* 2000;24:127-31.
- Kobayashi M, Takezawa S, Hara K, *et al*. Identification of a photoreceptor cell-specific nuclear receptor. *Proc Natl Acad Sci USA* 1999;96:4814-9.
- Milam AH, Rose L, Cideciyan AV, *et al*. The nuclear receptor *NR2E3* plays a role in human retinal photoreceptor differentiation and degeneration. *Proc Natl Acad Sci USA* 2002;99:473-8.
- Gerber S, Rozet JM, Takezawa SI, *et al*. The photoreceptor cell-specific nuclear receptor gene (*PNR*) accounts for retinitis pigmentosa in the Crypto-Jews from Portugal (Marranos), survivors from the Spanish Inquisition. *Hum Genet* 2000;107:276-84.
- Jacobson SG, Sumaroka A, Aleman TS, *et al*. Nuclear receptor *NR2E3* gene mutations distort human retinal laminar architecture and cause an unusual degeneration. *Hum Mol Genet* 2004;13:1893-902.
- Akhmedov NB, Piriev NI, Chang B, *et al*. A deletion in a photoreceptor-specific nuclear receptor mRNA causes retinal degeneration in the rd7 mouse. *Proc Natl Acad Sci USA* 2000;97:5551-6.
- Theodossiadi PG, Koutsandrea C, Kollia AC, *et al*. Optical coherence tomography in the study of the Goldmann-Favre syndrome. *Am J Ophthalmol* 2000;129:542-4.

IVF babies with ROP at higher gestational age and birth weight: implications of changing screening criteria

There is interest in reducing the criteria for retinopathy of prematurity (ROP) screening below the current guidelines of less than 32 weeks gestation and birth weight less than 1501 g.

Here we present three babies conceived by in vitro fertilisation (IVF) who were close to the limits of the current criteria and would not be identified should such changes be made.

Case reports

A female baby, twin 2 of an IVF pregnancy, born at 31+4 weeks with a birth weight of 1.27 kg developed bilateral stage 3 ROP with mild vascular changes (pre-plus disease), but did not reach the threshold for treatment.

A male baby, twin 1 of an IVF pregnancy, born at 31+5 weeks with a birth weight of 1.245 kg developed ROP that although sub-threshold was considered to require treatment. This was undertaken at 44 weeks postmenstrual age (PMA) and he responded well to laser therapy, with regression in both eyes.

A female baby, triplet 2 of an IVF pregnancy, born at 32 weeks with a birth weight of 1.31 kg developed bilateral stage 3 ROP. There was minimal vascular congestion and the retinopathy resolved spontaneously.

Comment

Babies born after assisted conception are more likely to be born preterm and of low birth weight.¹ This appears to be the result of increased numbers of multiple births with assisted conception (23% compared to 1% of those conceived naturally); both birth weight and gestational age fall in direct relation to the multiplicity of the pregnancy.

However, even singleton births resulting from assisted conception are more likely to be

premature and of low birth weight than those conceived naturally.²⁻⁴

Watts and Adams reported that IVF infants with ROP had lower gestational age and birth weight than those IVF infants who did not develop ROP.⁵ They also reported that assisted conception using IVF appears to be a risk factor for development of threshold ROP. Additionally, they reported a non-statistical trend for the IVF infants with stage 3 ROP to have a higher gestational age and birth weight than the non-IVF infants with stage 3 disease.

Blumenfeld *et al*,⁶ in a large series, reported no difference in the incidence or severity of ROP between singleton and multiple gestation babies.

The different outcomes of assisted conception have been postulated to be because the gametes are exposed to a variety of drugs, physically manipulated, nurtured in potentially hazardous conditions, and perhaps placed in an inappropriate uterine environment.⁴

Retinopathy of prematurity may affect larger and more mature babies who are conceived by IVF than those who are not. The three babies described here all developed ROP despite gestational ages greater than 31 weeks and birth weights greater than 1200 g. If the criteria for ROP screening are changed in the future, it is possible that some babies who develop ROP might fall outside the guidelines for screening.

M Minasian, A Fielder

Department of Paediatric Ophthalmology, Chelsea and Westminster Hospital London, UK

Correspondence to: Miss Meg Minasian, Chelsea and Westminster Hospital, 369, Fulham Road, London SW10 9NH, UK; megminasian@hotmail.com

doi: 10.1136/bjo.2004.062935

Accepted for publication 14 January 2005

References

- McKibbin M, Dabbs TR. Assisted conception and retinopathy of prematurity. *Eye* 1996;10:476-8.
- MRC Working Party on Children Conceived by In Vitro Fertilisation. Birth in Great Britain resulting from assisted conception, 1978-87. *BMJ* 1990;300:1229-33.
- Luke B. The changing pattern of multiple births in the United States: maternal and infant characteristics, 1973 and 1990. *Obstet Gynecol* 1994;84:101-6.
- McFaul PB, Patel N, Mills J. An audit of the obstetric outcome of a 148 consecutive pregnancies from assisted conception: implications for neonatal services. *Br J Obstet Gynaecol* 1003;100:820-5.
- Watts P, Adams GGW. In vitro fertilisation and stage 3 retinopathy. *Eye* 1996;10:476-8.
- Blumenfeld LC, Siatowski RM, Feuer WJ, *et al*. Retinopathy of prematurity in multiple-gestation pregnancies. *Am J Ophthalmol* 1998;125:197-203.

A novel mutation in the RDS gene in an Italian family with pattern dystrophy

The term "pattern dystrophy" (PD) of the retina refers to a group of inherited dystrophies characterised by deposition of abnormal pigment at the level of retinal pigment epithelium (RPE).¹

Several studies have correlated PD with mutations in the RDS gene.²⁻⁷ Therefore,

mutations in the same RDS gene have been reported to be associated with other retinal diseases.^{3,4}

Here we report the clinical features of an Italian family (fig 1) affected by autosomal dominant PD associated with a new mutation in the RDS gene.

Case reports

The proband I-1 is a 76 year old man who referred with progressive reduction of visual acuity at approximately 50 years of age; he showed an uncorrected visual acuity of 20/400 in the right eye and 20/100 in the left eye in lateral gaze position. Examination of the retina showed pink optic nerve heads, normal retinal vessels, retinal pigmented epithelial, and choriocapillaris atrophy in the peripapillary regions bilaterally and an extensive geographic atrophy that involved the posterior pole within the vascular arcades clearly demarcated from healthy appearing tissue in the periphery (fig 2A). Confocal scanning laser ophthalmoscope (cSLO) fundus autofluorescence imaging showed a central well circumscribed loss of autofluorescence corresponding to the atrophic area. Patient I-1 had abnormal rod and cone electroretinogram (ERG) responses (scotopic blue flash: 166 µV; normal 379 (SD 104) µV photopic: 43.5 µV; normal 210 (86) µV.

The electro-oculogram (EOG) cannot be performed.

Patient II-1, a 46 year old woman, at examination did not have any subjective visual complaint. She presented with a best corrected visual acuity of 20/20 in the right eye with a refraction of -0.75D, and 20/20 in the left eye uncorrected. At fundus examination, she showed a normal optic disc and retinal vessels in both eyes, with a characteristic yellowish subfoveal lesion with five “butterfly-shaped” radiating arms. On autofluorescence imaging, the funduscopy yellowish linear deposits in macular region are shown to be more fluorescent than the background (fig 2B). The yellowish butterfly-shaped lesions correspond to a radial hypo-fluorescence in the macular area, enclosed by a faint hyperfluorescence, revealed by fluorescein angiography.

Scotopic ERG tracing was reduced at 185 µV while the photopic tracing was in the normal range at 135 µV; the EOG revealed a decreased Arden ratio (RE 1.53; LE 1.60; normal ratio >1.65).

Patient II-2, a 45 year old woman, at 44 years of age complained of metamorphopsia, and 1 year later she reported a reduced clarity of central vision. At examination, she had a visual acuity of 20/20 in both eyes.

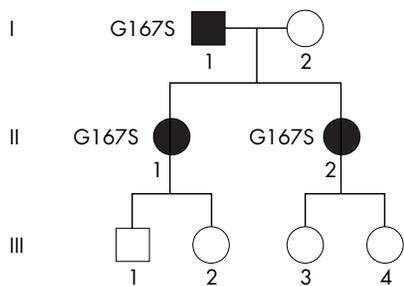

Figure 1 Pedigree of family with autosomal dominant pattern dystrophy. Square: male; circle: female; solid symbol: affected; open symbol: unaffected.

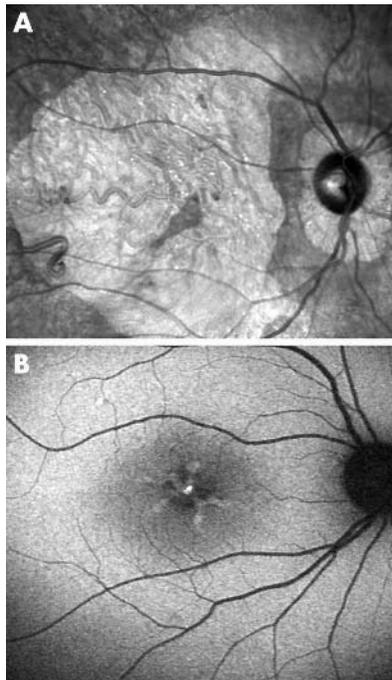

Figure 2 (A) Posterior pole of patient I-1, showing the sharply demarcated atrophy of retinal pigmented epithelium and inner choroid at the macula and around the optic disc. (B) Autofluorescence imaging of patient II-1 showed, in the macular region, linear radial fluorescent deposits corresponding to funduscopy yellowish butterfly-shaped lesions.

Amsler grid test revealed a waviness in the central field of the right eye. Fundus examination demonstrated normal disc and vessels. The perifoveal region had a lightly yellowish spots clustered at the level of the foveal and perifoveal area; the periphery was of healthy appearance. On autofluorescence imaging the macular lesions showed a high level of autofluorescence that better defined the abnormalities observed by ophthalmoscopy.

A fluorescein angiogram showed a hypo-fluorescent area in the macular region with a hyperfluorescent halo. There was a normal ERG (scotopic blue flash: 376 µV; photopic: 218 µV) and EOG such as colour vision testing.

Genotype analysis revealed a 497G→A transition in the exon 1 of the RDS gene leading to the amino acid change G167S. This base substitution segregated with the phenotype disease in all three affected family members and was not present in 50 unrelated control subjects.

Comment

The new mutation, described here, lies very close to the cysteine position 165 and 166 residues that have been suggested to be important for the ability of the peripherin protein to keep normal flattened outer segment disc morphology.⁸

The morphological changes associated with RDS mutations causing pattern dystrophies of the macula ranged from mild depigmentation of the fovea to advanced geographic atrophy or choroidal neovascularisation.^{6,9,10}

In this study the two younger patients (II-1 and II-2) showed typical lesions of

“butterfly-shaped” pattern dystrophy while the oldest one (I-1) had a severe geographic atrophy of the retina probably as an advanced evolution of lesions showed by his daughters.

The missense mutation in the RDS gene described in this report is associated with a relatively severe manifestation of PD in affected family members. The identification and further characterisation of mutations in the RDS gene may yield insight into the function of the peripherin protein, the pathogenesis of PD and other retinal dystrophies, and the development of treatment for these disabling visual disorders.

Acknowledgements

Grant support (FS and ER) PRIN 2002 COFIN-MURST.

F Testa, V Marini, S Rossi, E Interlandi, A Nesti, M Rinaldi, M Varano, C Garré, F Simonelli
Department of Ophthalmology, Seconda Università di Napoli, Via Pansini 5, 80131 Napoli, Italy

V Marini, C Garré

Department of Oncology, Biology and Genetics, University of Genova, Largo Rosanna Benzi, 10, 16132 Genova, Italy

M Varano

G B Bietti Foundation for the Study and Research in Ophthalmology, Via Livenza 3 00198 Roma, Italy

Correspondence to: Francesca Simonelli, P.zza Leonardo, 14, 80129 Napoli, Italy; frances@tin.it

doi: 10.1136/bjo.2004.064188

Accepted for publication 24 January 2005

Competing interests: none declared

References

- 1 Hiseh RC, Fine BS, Lyons JS. Patterned dystrophies of the retinal pigmented epithelium. *Arch Ophthalmol* 1977;**95**:429–35.
- 2 Nichols BE, Sheffield VC, Vandenburgh K, et al. Butterfly-shaped pigment dystrophy of the fovea caused by a point mutation in codon 167 of the RDS gene. *Nat Genet* 1993;**3**:202–7.
- 3 Wells J, Wroblewski J, Keen J, et al. Mutation in the human retinal degeneration slow (RDS) gene can cause either retinitis pigmentosa or macular dystrophy. *Nat Genet* 1993;**3**:213–18.
- 4 Weleber RG, Car RE, Murphey WH, et al. Phenotypic variation including retinitis pigmentosa, pattern dystrophy, and fundus flavimaculatus in a single family with a deletion of codon 153 or 154 of the peripherin/RDS gene. *Arch Ophthalmol* 1993;**111**:1531–42.
- 5 Richards SC, Creel DJ. Pattern dystrophy and retinitis pigmentosa caused by a peripherin/RDS mutation. *Retina* 1995;**15**:68–72.
- 6 Fossarello M, Bertini C, Galantuomo MS, et al. Deletion in the peripherin/RDS gene in two unrelated Sardinian families with autosomal dominant butterfly-shaped macular dystrophy. *Arch Ophthalmol* 1996;**114**:448–56.
- 7 Downes SM, Fitzke FW, Holder GE, et al. Clinical features of codon 172 RDS macular dystrophy: similar phenotype in 12 families. *Arch Ophthalmol* 1999;**117**:1373–83.
- 8 Goldberg AF, Loewen CJ, Molday RS. Cysteine residues of photoreceptor peripherin/rds: role in subunit assembly and autosomal dominant retinitis pigmentosa. *Biochemistry* 1998;**37**:680–5.
- 9 Yang Z, Lin W, Moshfeghi DM, et al. A novel mutation in the RDS/peripherin gene causes adult-onset foveomacular dystrophy. *Am J Ophthalmol* 2003;**135**:213–18.
- 10 Feist RM, White MF Jr, Skalka H, et al. Choroidal neovascularization in a patient with adult foveomacular dystrophy and a mutation in the

retinal degeneration slow gene (Pro 210 Arg).
Am J Ophthalmol 1994;**118**:259–60.

Preventing exposure keratopathy in the critically ill: a prospective study comparing eye care regimes

Microbial keratitis has been reported among critically ill patients and the need for effective eye care in the intensive care unit (ICU) has been recognised for some time.¹ However, different eye care regimes are not always evidence based² and there is no clear consensus defining the best form of eye care. A recent survey in the United Kingdom found that 75% of ICUs used Geliperim routinely as eye care, with 25% using ocular lubricants.³ Although Geliperim was originally designed as a wound dressing and there is no evidence to support its use in eye protection. Lacrilube, however, has been shown to be effective in reducing exposure keratopathy in sedated and paralysed patients.⁴ This prospective comparative study aims to assess the prevalence of corneal surface disease in ICU and the effectiveness of two different eye care regimes at preventing corneal surface disease.

Methods

Three main types of eye care are instituted at the discretion of nursing staff: (1) simple eye toilet; (2) Lacrilube alone; (3) Geliperim alone.

Patients admitted over a 4 month period were examined at weekly ophthalmology ward rounds for signs of ocular surface disease. All patients who spent less than 3 days on the unit and with primary orbital injury were excluded. The type of eye care regime was recorded as well as greatest vertical diameter of the palpebral aperture (mm), conjunctival chemosis, and length of stay. The cornea was assessed by instillation of fluorescein and viewing with cobalt blue light using an indirect ophthalmoscope and 20 dioptre lens. Corneal damage was graded from 1–6 according to severity using a previously described grading system (table 1). Conjunctival chemosis was graded from 1–3 (table 2) The sedation score and number of days that the patient were in the ICU were also recorded. Any patient found to have a compromised cornea was removed from the study and treated with prophylactic antibiotic ointment.

Table 1 Severity of ocular surface disease¹³

Grade I	Punctate epithelial erosions (PEEs) involving the inferior third of the cornea
Grade II	PEEs involving more than the inferior third of the corneal surface
Grade III	Macroepithelial defect (MED)
Grade IV	Stromal whitening in the presence of epithelial defect (SWED)
Grade V	Stromal scar
Grade VI	Microbial keratitis

Table 2 Severity of chemosis

Grade I	Conjunctival oedema without dellen formation
Grade II	Conjunctival oedema with dellen formation
Grade III	Conjunctival oedema with prolapse through palpebral aperture

Table 3 distribution of ocular surface disease

Simple eye toilet (n = 24)	No exposure keratopathy	11
	Grade I	4
	Grade II	6
	Grade III	3
Lacrilube (n = 13)	No exposure keratopathy	11
	Grade I	0
	Grade II	1
	Grade III	1
Geliperim (n = 10)	No exposure keratopathy	1
	Grade I	1
	Grade II	4
	Grade III	4

Results

Forty seven patients were recruited. A total of 24 were found to have exposure keratopathy (50%). These results are summarised in table 3. Twenty four patients were identified who received basic eye toilet alone (no Lacrilube or geliperim). Of these, 13 patients (54%) were found to have exposure keratopathy. Thirteen patients received Lacrilube as prophylaxis and two (15%) of these patients developed exposure keratopathy. Ten patients were treated with Geliperim alone and of these nine (90%) were found to have exposure keratopathy. In general, more severe keratopathy was seen in the Geliperim group. Statistical comparison of the three groups indicated that Lacrilube is a better prophylactic measure at preventing keratopathy than basic eye care alone (Fisher's exact test $p = 0.04$), and more effective than Geliperim (Fisher's exact test $p = 0.001$).

No significant variance was detected in the groups between sedation score ($p = 0.45$ Kruskal-Wallis) and number of days in the ICU ($p = 0.09$ Kruskal-Wallis). No skew in other ophthalmic variables, such as degree of conjunctival chemosis (Kruskal-Wallis $p = 0.056$) and palpebral aperture was found, with no significant variance between the groups (Kruskal-Wallis $p = 0.41$).

Comment

Microbial keratitis is almost always preceded by compromise of the corneal epithelium. The immune defences of the eye are predominantly innate and consist of a combination of mechanical, anatomical, physiological, and barrier defence mechanisms. These include an intact corneal epithelium and the constant blinking action of the eyelids. The

tear film also has important antimicrobial components such as lactoferrin, β lysin and immunoglobulins.⁵

ICU patients are often sedated and paralysed leading to incomplete eyelid closure. Critical illness is frequently associated with capillary leak and fluid retention that causes peripheral oedema and conjunctival oedema. As a result, these patients are susceptible to exposure keratopathy.⁶ The breakdown of the innate ocular defences of the eye is known to predispose to opportunistic infection. There have been many reports of *Pseudomonas* and *Acinetobacter* infections causing microbial keratitis among the critically ill.⁷ It is thought that procedures such as endotracheal suctioning may lead to aerosol inoculation of the susceptible patients' corneal surface by respiratory tract organisms.^{8–9} The need for effective eye care has been recognised for some time¹⁰ and although data exist to compare moist chamber treatments with ocular lubricants,^{11–12} no data exist to compare the efficacy of polyacrylamide Hydrogelt (Geliperim) and ocular lubricants. We also note that Geliperim has been designed as a wound dressing and does not have a devices licence for eye care.

Our data suggest that the use of Lacrilube is more effective than Geliperim or basic eye care. Further research is clearly needed in this area.

D G Ezra, G Lewis, M Healy, A Coombes

Departments of Ophthalmology and Intensive Care Medicine, Royal London Hospital, London E1 1BB, UK

Correspondence to: Mr D G Ezra, Royal London Hospital, London E1 1BB, UK; daniel_ezra@hotmail.com

doi: 10.1136/bjo.2004.062406

Accepted for publication 17 January 2005

References

- Hutton WL, Sexton RR. Atypical pseudomonas corneal ulcers in semicomatose patients. *Am J Ophthalmol* 1972;**73**:37–9.
- Laight SE. The efficacy of eye care for ventilated patients: outline of an experimental comparative research pilot study. *Intensive Crit Care Nurs* 1996;**12**:16–26.
- King DJ, Healy M. Prevention of eye disease in intensive care—a telephone survey. *Int Care Med* 2003;**29**:15(Suppl).
- Lenart SB, Garrity JA. Eye care for patients receiving neuromuscular blocking agents or propofol during mechanical ventilation. *Am J Crit Care* 2000;**9**:188–91.
- McClellan KA. Mucosal defenses of the outer eye. *Surv Ophthalmol* 1997;**42**:233–46.
- Mercieca F, Suresh P, Morton A, et al. Ocular surface disease in intensive care unit patients. *Eye* 1999;**13**:231–6.
- Kirwan J, Potamis R. Microbial Keratitis in intensive care. *BMJ* 1997;**314**:433–4.
- Ommeslag D, Colardyn F, De Laey JJ. Eye infections caused by respiratory pathogens in mechanically ventilated patients. *Crit Care Med* 1987;**15**:80–1.
- Dua H. Bacterial keratitis in the critically ill and comatose patient. *Lancet* 1998;**351**:387–8.
- Parkin B, Turner A, Moore E, et al. Bacterial keratitis in the critically ill. *Br J Ophthalmol* 1997;**81**:1060–3.
- Cortese D, Capp L, McKinley S. Moisture chamber versus lubrication for the prevention of corneal epithelial breakdown. *Am J Crit Care* 1995;**4**:425–8.
- Koroloff N, Boots R, Lipman J, et al. A randomised controlled study of the efficacy of

hypromellose and Lacri-Lube combination versus polyethylene/Cling wrap to prevent corneal epithelial breakdown in the semiconscious intensive care patient. *Intensive Care Med* 2004;**30**:1122-6.

- 13 **Mercieca F, Suresh P.** Ocular surface disease in intensive care patients. *Eye* 1999;**13**:231-6.

Ethmoidal sinus mucocele: an unusual cause of acquired Brown syndrome

Brown syndrome was first characterised in 1950 by Harold Whaley Brown as a restrictive limitation to elevation in adduction.¹ On the basis of surgical findings Brown implicated a shortened superior oblique (SO) tendon sheath as the cause of this syndrome. Most subsequent reports have alternatively proposed an abnormality in the trochlear-SO tendon complex as the cause of restriction to elevation in adduction. Although various causes of acquired Brown syndrome have been described, its association with ethmoidal mucocele is very rare.

Case report

A 38 year old man noted sudden onset of binocular vertical diplopia appreciable in levoversion and relieved with chin-up position. There was no history of trauma or any medical illness.

Uncorrected visual acuity was 20/20 in both eyes. A soft compressible tender mass measuring 2×2 cm on the superonasal aspect of the right upper lid extending from the trochlea to the medial canthal tendon was noted. Motility examination showed under-elevation in adduction of the right eye mimicking Brown syndrome (fig 1). A right hypotropia of 2Δ in primary gaze increasing to 4Δ in left and upgaze was present.

Contrast magnetic resonance imaging (MRI) (fig 2) revealed an expansile non-enhancing 3-4 cm mass of the right ethmoidal sinus having an intraorbital extraconal extension consistent with a mucocele. The mass appeared to be pressing on the globe causing effacement of the right medial rectus and superior oblique tendon with anterolateral displacement of the trochlea. Endoscopic removal of the mass with subsequent pathology confirmed the diagnosis of mucocele. Following endoscopic removal the patient was asymptomatic for diplopia. Upgaze ability in adduction was improved, but still moderately limited.

Comment

Various aetiologies of acquired Brown syndrome have been described such as frontal sinus surgery,² blepharoplasty,³ chronic sinusitis, trauma, inflammatory,⁴ systemic lupus



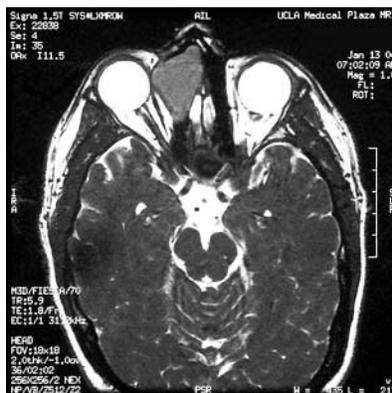

Figure 2 Orbital contrast MRI showing non-enhancing 3-4 cm mass of the right ethmoidal sinus having an intraorbital extraconal extension.

erythematosis,⁵ and restrictive fibrous bands. An isolated case of acquired Brown syndrome caused by a fronto-ethmoidal mucocele has been reported.⁶ High resolution MRI demonstrated varied abnormalities in both congenital and acquired Brown syndrome such as traumatic or iatrogenic scarring, avulsion of the trochlea, cyst in the superior oblique tendon, inferior displacement of the lateral rectus pulley, and fibrous restrictive bands extending from the trochlea to the globe.⁷

According to the anatomic abnormalities noted by MRI, four distinct mechanisms of Brown syndrome were identified: trochlear damage, SO tendon abnormalities, abnormalities of rectus extraocular muscle pulleys, and congenital abnormalities of SO muscle.⁷ MRI can define the pathological anatomical abnormalities causing Brown syndrome, thereby individualising surgical management without reliance on extensive exploratory surgery.

R Bhola, A L Rosenbaum

Jules Stein Eye Institute, University of California Los Angeles, CA, USA

Correspondence to: Arthur L Rosenbaum, MD, Jules Stein Eye Institute, 100 Stein Plaza, David Geffen School of Medicine at UCLA, Los Angeles, CA 90095-7002, USA; rosenbaum@jsei.ucla.edu

ALR is a recipient of a Research to Prevent Blindness Physician-Scientist Merit Award.

doi: 10.1136/bjo.2004.062349

Accepted for publication 20 December 2004

Competing interests: none declared



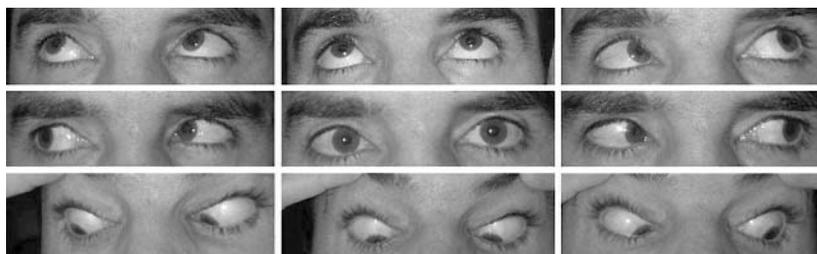

Figure 1 Preoperative versions of subject in nine diagnostic positions of gaze, demonstrating under-elevation on adduction of the right eye.

References

- 1 **Brown HW.** Congenital structural muscle anomalies. In: Allen JH, ed. *Strabismus ophthalmic symposium*. St Louis: CV Mosby, 1950:205-36.
- 2 **Rosenbaum AL, Astle WF.** Superior oblique and inferior rectus muscle injury following frontal and intranasal sinus surgery. *J Pediatr Ophthalmol Strabismus* 1985;**22**:194-202.
- 3 **Levine MR, Boynton J, Tenzel RR, et al.** Complications of blepharoplasty. *Ophthalmic Surg* 1975;**6**:47-53.
- 4 **Hermann JS.** Acquired Brown's syndrome of inflammatory origin. *Arch Ophthalmol* 1978;**96**:1228-32.
- 5 **Whitefield L, Isenberg DA, Brazier DJ, et al.** Acquired Brown's syndrome in systemic lupus erythematosus. *Br J Rheum* 1995;**34**:1092-4.
- 6 **Lacy PD, Rhatigan M, Colreavy MP, et al.** Acquired Brown's syndrome caused by a fronto-ethmoidal mucocele. *Aust N Z J Surg* 2000;**70**:688-9.
- 7 **Demer JL, Bhola R, Ortube MC, et al.** High resolution magnetic resonance imaging demonstrates varied anatomic abnormalities in Brown's syndrome. In: Abstracts of the Annual Meeting of the American Association of Pediatric Ophthalmology and Strabismus, 27-31 March 2004. Washington DC, Paper 15.

Ocular presentation of the SAPHO syndrome

SAPHO syndrome (synovitis, acne, pustulosis, hyperostosis, and osteitis) is a seronegative spondylarthropathy. The term, introduced in 1987, describes a syndrome with various previous pseudonyms: multifocal recurrent osteomyelitis; arthritis with acne; and osteitis with pustulosis palmaris and plantaris.¹ Skeletal changes are commonest in the chest wall and skull involvement is uncommon.^{2,3} We present an unusual case of orbital SAPHO syndrome.

Case report

An 18 year old woman presented with 5 months' retrobulbar pain, 2 weeks' decreased vision, and a protruding appearance of her left eye. Previous medical history included thoracic spinal osteomyelitis aged 7. Her grandfather had suffered from a multifocal, recurrent osteomyelitis.

Visual acuity (VA) was 6/6 right eye and 6/9 left eye. There was 3 mm left axial proptosis with restricted elevation. Pupil reactions, colour vision, and funduscopy were normal in both eyes. CT scan showed lytic bone lesions and soft tissue swelling around the left anterior clinoid process and sphenoidal wings (fig 1A).

The episode was treated with oral NSAIDs. Three months later repeat CT showed the previously observed lytic areas had become sclerotic (fig 1B). A bone scan showed uptake in the left orbit and the area of the spine previously affected by osteomyelitis.

Ten months after the left sided presentation she developed headache for 2 days, diplopia, and decreased right vision. VA was 6/36 right eye, with 1 mm proptosis, 2 mm ptosis, and restricted right eye abduction. Pupil reactions, colour vision and funduscopy were normal. CT and MRI (figs 1C and 2) revealed multiple lytic areas around the right anterior clinoid process and sphenoidal wings. Prominence of the right superior orbital vein and optic nerve sheath indicated a degree of orbital apex syndrome. Treatment was with oral NSAIDs

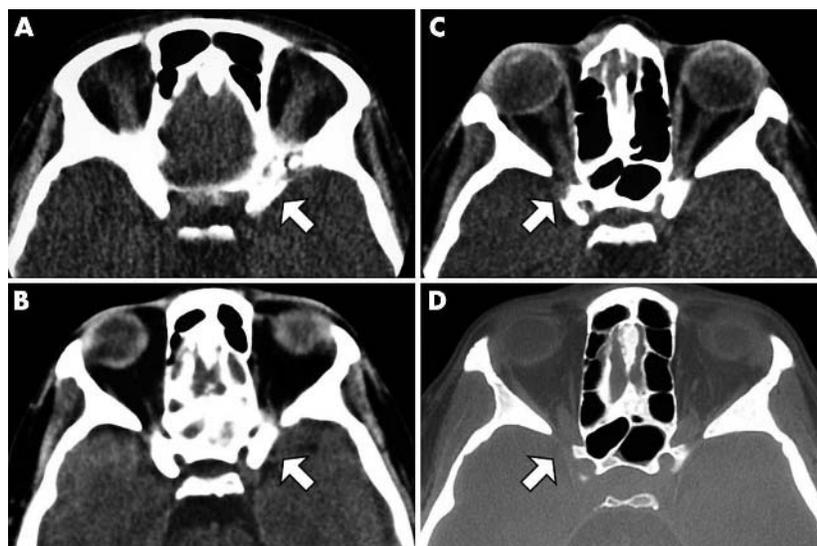

Figure 1 Axial CT scan images taken during the period July 2001 to October 2003, with arrows highlighting the area of interest in each image. (A) July 2001, showing lytic areas within the bones around the left anterior clinoid process. (B) October 2001, the left lytic areas have been replaced by sclerosis. (C) May 2002, showing lytic areas within the bones around the right anterior clinoid process. (D) October 2003, the right eye changes have resolved.

and pamidronate infusions. One month later VA was 6/9 right eye, and the other signs had resolved.

Eight months later biopsy of a left temporal bone lesion showed a mixture of fibrous tissue, foci of inflammation, and new bone formation. She has not developed any dermatological lesions.

Comment

Diagnosis of SAPHO syndrome depends on one of the following being present: (1) multifocal osteitis without skin manifestations; (2) sterile joint inflammation associated with pustules of palms or soles, psoriasis, acne, or hidradenitis; (3) sterile osteitis in presence of any skin manifestation.⁴

The pathogenesis is poorly understood. Fibrotic hyperostosis, a process which occurs alone in fibrous dysplasia, follows an initial acute osteolysis. Histologically a mixture of bone necrosis, new bone formation, fibrosis, and inflammation are seen.⁵ Links to HLA B27, spondyloarthropathy, Crohn's disease, ulcerative colitis, Behçet's disease,⁶ and

Propionibacterium acnes have been suggested. Broad spectrum antibiotic treatment has not been shown to be effective.⁷

Radiologically, combinations of osteolysis, bone infarction-like lesions, and hyperostosis are seen.⁸ Differential diagnosis includes suppurative osteomyelitis, metastases, idiopathic orbital inflammation, and Langerhans cell histiocytosis. CT is indispensable in distinguishing these.

Pain is the commonest symptom, usually controlled with NSAIDs alone. Second line agents are pamidronate (anti-osteoclastic and anti-inflammatory) and corticosteroids. Third line agents include sulfasalazine, colchicines, and methotrexate.^{2,9}

This case had the intriguing feature of bilateral optic canal involvement. Management with NSAIDs and pamidronate produced a good outcome.

**M Smith, A Buller, R Radford, R Lait,
B Leatherbarrow**

Manchester Royal Eye Infirmary and Central Manchester and Manchester Childrens University Hospital NHS Trust, Manchester, UK

Correspondence to: Mr B Leatherbarrow, Manchester Royal Eye Hospital, Oxford Road, Manchester M13 9WH, UK; ballin@migthy-micro.co.uk

doi: 10.1136/bjo.2004.057430

Accepted for publication 20 January 2005

Sponsorship: Nil.

Competing interests: none declared

References

- 1 **Chamot AM**, Benhamou CL, Kahn MF, *et al*. Le syndrome acné pustuleuse hyperostose osteite (SAPHO). Résultats d'un enquête nationale. 85 observations. *Rev Rhum Mal Osteoartic* 1997;**54**:187-96.
- 2 **Hayem G**, Bouchaud Chabot A, Benali K, *et al*. SAPHO syndrome: a long term follow up of 120 cases. *Sem Arthritis Rheum* 1999;**29**:159-71.
- 3 **DiMeo F**, Clatterbuck RE, Li KW, *et al*. Synovitis, acne, pustulosis, hyperostosis and osteitis

syndrome presenting as a primary calvarial lesion. *J Neurosurg* 2000;**93**:693-7.

- 4 **Kahn MF**. Actualité du syndrome SAPHO. *Presse Med* 1995;**24**:338-40.
- 5 **Ouri H**, Takahara M, Ishikawa A, *et al*. Radiological features of long bones in synovitis, acne, pustulosis, hyperostosis, osteitis syndrome and their correlation with pathological findings. *Mod Rheum* 2002;**12**:56-63.
- 6 **Caravatti M**, Wiesel P, Uebelhart D, *et al*. Coincidence of Behçet's disease and SAPHO syndrome. *Clin Rheumatol* 2002;**21**:324-7.
- 7 **Leirisalo-Repo M**. Enteropathic arthritis, Whipple's disease, juvenile spondyloarthropathy, uveitis and SAPHO syndrome. *Curr Opin Rheumatol* 1995;**7**:284-9.
- 8 **Foley MR**, Moshfeghi DM, Wilson MW, *et al*. Orbital inflammatory syndromes with systemic involvement may mimic metastatic disease. *Ophthalm Plast Reconstr Surg* 2003;**19**:324-7.
- 9 **Guignard S**, Job Descandre C, Sayaq Bouhris V, *et al*. Pamidronate treatment in SAPHO syndrome. *Joint, Bone, Spine* 2002;**69**:392-6.

BOOK REVIEW

Management of Cataracts and Glaucoma

Anne Louise Coleman, John C Morrison, eds. London: Taylor and Francis, 2005, pp 140; £95. ISBN 1841842710.

Overall, this is an excellent book. It is a concise, informative discussion of the major issues surrounding the management of cataracts and glaucoma. It covers current opinion on this topic, including controversies and new treatment modalities; it is both stimulating and thought provoking. Each chapter is written by one or two highly regarded glaucoma experts and thus it has a very broad perspective on this subject. The contributors present their strategic thinking, surgical techniques, and share their "pearls of wisdom."

This is an extremely worthwhile text for the glaucoma subspecialist and general ophthalmologist. In some respects it is perhaps too advanced for the junior trainee, although it has detailed surgical instructions and photographs and would be valuable for those learning glaucoma surgery.

In the first chapter ophthalmic anaesthetists discuss the philosophy and challenges of ophthalmic anaesthesia in routine, paediatric, and sick individuals. This is a very detailed and informative presentation of the different anaesthetic modalities for cataract and glaucoma surgery. Next, cataract surgery in patients with pre-existing glaucoma is discussed. It mentions the specific hazards encountered in cataract surgery on patients with pre-existing glaucoma, with special techniques to counter them. It also covers cataract surgery in patients with previous glaucoma surgery including drainage devices. Both of these chapters were very educational and well written.

Keith Barton considers "trabeculectomy alone." In particular, he addresses situations in which trabeculectomy alone may be appropriate, and also the potential negative aspects. There is a detailed description of his

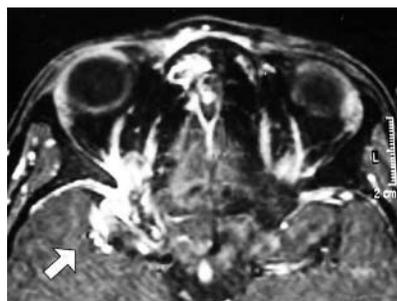

Figure 2 A T1 weighted axial MRI scan image taken at presentation of right sided symptoms in May 2002, showing prominent extraosseous enhancement around the right anterior clinoid process, orbital apex, superior orbital fissure, extending to involve the periorbita (arrow).

surgical technique, including discussion of releasable sutures and antimetabolites. A brief discussion of intraoperative hazards and postoperative complications is included. This chapter is particularly educational for those learning trabeculectomy surgery.

Aqueous drainage implants are covered by Richard Hill and George Baerveldt. They are presented in detail, including surgical techniques, postoperative care, and the treatment of complications. This chapter is excellent, especially for those who insert drainage devices infrequently.

Next there is a detailed discussion of non-penetrating glaucoma surgery (NPGS). The techniques include deep sclerectomy, implants (collagen, hyaluronic acid, and acrylic), viscocanalostomy, and Nd-YAG goniopuncture. Again there is detailed discussion of the surgical techniques, including excellent illustrations. Complications and their management are covered well. The authors presented this technique in such glowing light that I wondered why we aren't all performing non-penetrating glaucoma surgery? One criticism is that these procedures are presented as being "safer but not less efficient (when performed by a NPGS trained surgeon) than trabeculectomies." There are numerous studies which have demonstrated that when comparing NPGS and trabeculectomies, lower pressures were achieved with traditional surgery; however, they do support the observation that complication rates are lower with NPGS. Also trabeculectomies have a higher probability of success over time, thus trabeculectomy could be more suitable for patients with higher intraocular pressure levels

or longer life expectancies. Also I think there was inadequate emphasis on the greater technical difficulties encountered with NPGS.

One site versus two site combined cataract and glaucoma surgery is discussed at length. Joseph Caprioli and Michelle Banks present a very useful algorithm for the surgical approach to patients with cataract and glaucoma, and when to proceed to cataract surgery alone, combined surgery, or trabeculectomy alone.

There are two interesting and useful chapters looking at combined cataract-aqueous drainage device surgery and combined cataract-non-penetrating glaucoma surgery. Their benefit here is that there is a discussion of issues that are not often addressed in other texts or studies.

The last chapter covers alternative techniques to be used with cataract surgery. Endoscopic cyclophotocoagulation and trabeculectomy ab externo are presented, including the techniques and complications. Endoscopic photocoagulation is a promising technique and deserves further consideration, especially in view of the popularity of transcleral cyclodiode ciliary ablation in the United Kingdom.

Overall, this book presents a concise, well written, up to date, and comprehensive review of the management of cataracts and glaucoma. This is a book I definitely recommend.

N Spencer

Bristol Eye Hospital, Lower Maudlin Street,
Bristol BS1 2LX, UK;
bluegreeniris@hotmail.com

NOTICES

EVER 2005 meeting

This will take place on 5-8 October 2005 in Vilamoura, Portugal. For further details please contact: Christy Lacroix, EVER Secretary, Kapucijnenvoer 33, B-3000 Leuven, Belgium (tel: +32 (0)16 233 849; fax +32 (0)16 234 097; email:ever@skynet.be).

World Ophthalmology Congress 2006 – Brazil

The World Ophthalmology Congress (which is replacing the International Congress of Ophthalmology) is meeting in February 2006 in Brazil.

For further information on the congress and committees, scientific program and coordinators of different areas are available at the congress website www.ophthalmology2006.com.br

Red eye

The latest issue of *Community Eye Health* (No 53) discusses the role of primary care in the treatment of red eye. For further information please contact: Journal of Community Eye Health, International Resource Centre, International Centre for Eye Health, Department of Infectious and Tropical Diseases, London School of Hygiene and Tropical Medicine, Keppel Street, London WC1E 7HT, UK (tel: +44 (0)20 7612 7964; email: Anita.Shah@lshtm.ac.uk; online edition: www.jceh.co.uk). Annual subscription (4 issues) UK £28/US\$45. Free to developing country applicants.