



Cover image: Peacock-eyed: hundred eyes on the peacock's tail. See page 1105.

Editors-in-Chief

Harminder S Dua (UK)
Arun D Singh (USA)

Translation Editors

Evelyn Fu (USA)
José Gomes (Brazil)
Alvin Kwok (Hong Kong)
Merce Morral Palau (Spain)
David Pelayes (Argentina)
Daniel de Souza Pereira (Brazil)

Editorial Office

BMJ Publishing Group Ltd,
BMA House, Tavistock Square,
London WC1H 9JR, UK
T: +44 (0)20 7383 6170
F: +44 (0)20 7383 6668
E: bjo@bmjgroup.com

ISSN: 0007-1161 (print)
ISSN: 1468-2079 (online)

Impact factor: 2.934

Disclaimer: British Journal of Ophthalmology is owned and published by BMJ Publishing Group Ltd, a wholly owned subsidiary of the British Medical Association. The owner grants editorial freedom to the Editor of British Journal of Ophthalmology.

British Journal of Ophthalmology follows guidelines on editorial independence produced by the World Association of Medical Editors and the code on good publication practice of the Committee on Publication Ethics.

British Journal of Ophthalmology is intended for medical professionals and is provided without warranty, express or implied. Statements in the journal are the responsibility of their authors and advertisers and not authors' institutions, the BMJ Publishing Group Ltd or the BMA unless otherwise specified or determined by law. Acceptance of advertising does not imply endorsement.

To the fullest extent permitted by law, the BMJ Publishing Group Ltd shall not be liable for any loss, injury or damage resulting from the use of British Journal of Ophthalmology or any information in it whether based on contract, tort or otherwise. Readers are advised to verify any information they choose to rely on.

Copyright: © 2011 BMJ Publishing Group Ltd. All rights reserved; no part of this publication may be reproduced, stored in a retrieval system or transmitted in any form or by any means, electronic, mechanical, photocopying, recording or otherwise without the prior permission of British Journal of Ophthalmology.

British Journal of Ophthalmology is published by BMJ Publishing Group Ltd, typeset by TNQ Books & Journals, Chennai, India and printed in the UK on acid-free paper by Latimer Trend & Co Ltd, Plymouth.

British Journal of Ophthalmology (ISSN 0007-1161) is published monthly by BMJ Publishing Group and distributed in the US by Mercury International Ltd. Periodicals postage paid at Rahway, NJ. POSTMASTER: Send address changes to BJO, Mercury International Ltd, 365 Blair Road, Avenel, NJ 07001, USA

Editorials

1041 Much froth over bubbles
H S Dua, D G Said

1043 Management of orbital inflammation
B O'Donnell

Reviews

1044 Management of keratoconus: current scenario
V Jhanji, N Sharma, R B Vajpayee

1051 Submacular haemorrhages associated with neovascular age-related macular degeneration
D H W Steel, S S Sandhu

Global issues

1058 What is the appropriate age range of individuals to be included in a survey to estimate the prevalence of trachomatous trichiasis?
K Jefitha, R Hillary, R Le Mesurier, M Mwanthi, J Keffe

1061 Prevalence and causes of registered blindness in the largest federal state of Germany
R P Finger, R Fimmers, F G Holz, H P N Scholl

Original articles Clinical science

1068 Treatment of severe idiopathic orbital inflammation with intravenous methylprednisolone
W R Bijlsma, D Paridaens, R Kalmann

1072 Retinoblastoma in the Beijing Tongren Hospital from 1957 to 2006: clinicopathological findings
S Bai, R Ren, J Shi, X Xu, J Zhao, F Gao, L Li, L Shen, B Li, J B Jonas

1077 Optic nerve gliomas: role of Ki-67 staining of tumour and margins in predicting long-term outcome
S N Yeung, V A White, M Nimmo, J Rootman

1082 Prediction error and myopic shift after intraocular lens implantation in paediatric cataract patients
N E D Hoevenaars, J R Polling, R C W Wolfs

1086 Outcome of cataract surgery with primary intraocular lens implantation in children
J Ram, N Gupta, J S Sukhija, M Chaudhary, N Verma, S Kumar, S Severia

1091 Development and distribution of refractive error in children with Down's syndrome
M Al-Bagdady, P J Murphy, J M Woodhouse

1098 Evaluation of factors influencing distance stereoacuity on Frisby—Davis Distance Test (FD2) in intermittent exotropia
R Saxena, A Kakkar, V Menon, P Sharma, S Phuljhele

1102 The effects of midazolam on intraocular pressure in children during examination under sedation
I Oberacher-Velten, C Prasser, J Rochon, K-P Ittner, H Helbig, B Lorenz

1106 Pressure—cornea—vascular index (PCVI) for predicting disease progression in normal tension glaucoma
D Y L Leung, M E Iliev, P Chan, N Baig, S C C Chi, C C Y Tham, D S C Lam

1111 Sustained elevation of intraocular pressure after intravitreal injections of anti-VEGF agents
T J Good, A E Kimura, N Mandava, M Y Kahook

1115 Comparing the ganglion cell complex and retinal nerve fibre layer measurements by Fourier domain OCT to detect glaucoma in high myopia
N R Kim, E S Lee, G J Seong, S Y Kang, J H Kim, S Hong, C Y Kim

1122 Comparing rates of retinal nerve fibre layer loss with GDxECC using different methods of visual-field progression
D S Grewal, M Sehi, D S Greenfield, The Advanced Imaging in Glaucoma Study Group

1128 Anatomical and functional impairment of the retina and optic nerve in patients with anorexia nervosa without vision loss
M M Moschos, F Gonidakis, E Varsou, I Markopoulos, A Rouvas, I Ladas, G N Papadimitriou



[MORE CONTENTS ▶](#)



This article has been chosen by the Editor to be of special interest or importance and is freely available online.



Articles carrying the Unlocked Logo are freely available online under the BMJ Journals unlocked scheme. See <http://bjo.bmj.com/info/unlocked.dtl>

C O P E COMMITTEE ON PUBLICATION ETHICS

This journal is a member of and subscribes to the principles of the Committee on Publication Ethics

www.publicationethics.org.uk



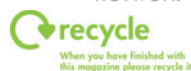

- 1134** Localisation and significance of in vivo near-infrared autofluorescent signal in retinal imaging

S Schmitz-Valckenberg, D Lara, S Nizari, E M Normando, L Guo, A R Wegener, A Tufail, F W Fitzke, F G Holz, M F Cordeiro

- 1140** Short wavelength fundus autofluorescence versus near-infrared fundus autofluorescence, with microperimetric correspondence, in patients with geographic atrophy due to age-related macular degeneration

E Pilotto, S Vujosevic, R Melis, E Convento, P Sportiello, E Alemany-Rubio, S Segalina, E Midea

Laboratory science

- 1145** Calcification in retinoblastoma: histopathologic findings and statistical analysis of 302 cases

J Levy, S Frenkel, M Baras, M Neufeld, J Pe'er

- 1151** Inhibition of vascular endothelial growth factor (VEGF) is sufficient to completely restore barrier malfunction induced by growth factors in microvascular retinal endothelial cells

H L Deissler, H Deissler, G E Lang

- 1157** Correlation between high-resolution optical coherence tomography (OCT) images and histopathology in an iodoacetic acid-induced model of retinal degeneration in rabbits

Y Yamauchi, T Agawa, R Tsukahara, K Kimura, N Yamakawa, M Miura, H Goto

- 1161** Correlation between high-resolution optical coherence tomography (OCT) images and histopathology in an *N*-methyl-*N*-nitrosourea—induced retinal degeneration rat model

Y Yamauchi, K Kimura, T Agawa, R Tsukahara, M Mishima, N Yamakawa, H Goto

Education

- 1166** Cochrane Eyes and Vision Group (CEVG)

Y C Yap, S Fraser, R Wormald

- 1168** Giant orbital schwannoma with fluid—fluid levels

N Pushker, R Meel, S Sharma, M S Bajaj, S Kashyap, S Sen

- 1169** Optical coherence tomographical findings in a case of varix of the vortex vein ampulla

R A Ismail, A Sallam, H J Zambarakji

PostScript

- 1171** Letters

- 1179** Book review

- 1179** Retraction

Cover illustration

- 1105** Peacock-eyed: hundred eyes on a peacock's tail

T Khatib, A Dua, A D Singh, H S Dua